GYNECOLOGIC CANCERS (NS REED, SECTION EDITOR)

# What Is the Best Preoperative Imaging for Endometrial Cancer?

Ingfrid S. Haldorsen<sup>1,2</sup> · Helga B. Salvesen<sup>3,4</sup>

Published online: 27 February 2016 © The Author(s) 2016. This article is published with open access at Springerlink.com

Abstract Although endometrial cancer is surgicopathologically staged, preoperative imaging is recommended for diagnostic work-up to tailor surgery and adjuvant treatment. For preoperative staging, imaging by transvaginal ultrasound (TVU) and/or magnetic resonance imaging (MRI) is valuable to assess local tumor extent, and positron emission tomography-CT (PET-CT) and/or computed tomography (CT) to assess lymph node metastases and distant spread. Preoperative imaging may identify deep myometrial invasion, cervical stromal involvement, pelvic and/ or paraaortic lymph node metastases, and distant spread, however, with reported limitations in accuracies and reproducibility. Novel structural and functional imaging techniques offer visualization of microstructural and functional tumor characteristics, reportedly linked to clinical phenotype, thus with a potential for improving risk stratification. In this review, we summarize the reported staging performances of conventional and novel preoperative imaging methods and provide an overview of promising novel imaging methods relevant for endometrial cancer care.

This article is part of the Topical Collection on *Gynecologic Cancers* 

Ingfrid S. Haldorsen ingfrid.haldorsen@helse-bergen.no

- <sup>1</sup> Department of Radiology, Haukeland University Hospital, Jonas Liesvei 65, Postbox 7800, 5021 Bergen, Norway
- <sup>2</sup> Section for Radiology, Department of Clinical Medicine, University of Bergen, 5020 Bergen, Norway
- <sup>3</sup> Department of Obstetrics and Gynecology, Haukeland University Hospital, 5020 Bergen, Norway
- <sup>4</sup> Department of Clinical Science, University of Bergen, 5020 Bergen, Norway

Keywords Endometrial cancer · Preoperative imaging · Staging · Vaginal ultrasound · Computed tomography · Magnetic resonance imaging · Diffusion weighted imaging · Positron emission tomography · Imaging biomarkers

### Introduction

Endometrial cancer is the most common gynecologic malignancy in high-income countries, and the incidence is increasing [1]. Most patients are diagnosed at an early stage with tumors still confined to the uterine corpus in around 75 %. However, after primary surgery, around 15–20 % of these tumors recur in the vagina/pelvis (~ one third of recurrences) or at distant sites (~ two thirds of recurrences) [2]. The overall 5-year survival of endometrial cancer for all stages is around 80 % [3]; however, in the metastatic setting, the prognosis is dismal with reported median survival of only 7–12 months [4].

Adjuvant treatment and follow-up after primary surgery for endometrial cancer has since 1988 been guided according to the surgical International Federation of Gynecology and Obstetrics (FIGO) staging systems, which was last revised in 2009 [5]. In addition to risk classification based on investigation of preoperative uterine biopsies, conventional imaging methods, i.e., transvaginal ultrasound (TVU), magnetic resonance imaging (MRI), computed tomography (CT), and positron emission tomography-CT (PET-CT) have, however, long been employed at many centers in order to improve the optimization of risk classification to tailor primary surgical procedure and systemic therapeutic strategy [6]. Although these imaging methods may provide information about likely tumor stage based on conventional imaging findings (e.g., signs of deep myometrial invasion, cervical stromal invasion, and pelvic and/or paraaortic lymph node metastases), the



reported accuracies for preoperative staging of endometrial cancer by conventional imaging have not yet been good enough to be accepted to replace surgical staging including lymphadenectomy, in particular for high-risk histology, at many centers.

Novel functional imaging methods within US, MRI and PET-CT, have long gained increasing interest, representing promising additional imaging tools in the characterization of various cancers, including endometrial cancers [7•, 8, 9•, 10-14, 15•, 16]. These advanced imaging methods may enable visualization and quantification of functional and microstructural tumor characteristics that may be closely linked to clinical phenotype, tumor stage, prognostic histomorphological tumor markers, and eventually outcome [9•, 10, 13, 14, 17]. Thus, both conventional and functional imaging may potentially provide preoperative imaging biomarkers in endometrial cancer relevant for treatment and prognosis that could be translated into the clinic to improved risk stratified for individualizing patient treatment. This has the potential to increase clinical benefit through reducing costs and side effects from unnecessary overtreatment in low-risk patients in combination with maintaining the optimal and more comprehensive therapeutic strategy for high-risk patients.

This review provides an overview of current conventional and novel imaging methods for preoperative staging of endometrial cancer and their corresponding reported staging performances. The promising role of novel functional imaging methods to yield potential new imaging biomarkers for improved preoperative risk stratification in endometrial cancer is also discussed.

# Treatment and Staging of Endometrial Cancer

Primary surgical treatment of endometrial cancer is clinically guided by a range of approaches to predict surgical FIGO stage by estimating risk for lymph node metastases and distant spread from endometrial biopsies and preoperative imaging (Table 1). For putative FIGO stage I (tumor confined to the uterine corpus) in low-risk endometrial cancer (endometrioid adenocarcinoma grades 1 and 2 with myometrial infiltration <50 %), with low risk for lymph node spread (Table 1), the surgical procedure is normally limited to simple hysterectomy and bilateral salpingo-oophorectomy (BSO), whereas in intermediate- and high-risk endometrial cancer (endometrioid adenocarcinomas, grades 1 and 2 with myometrial infiltration  $\geq$ 50 %; endometrioid adenocarcinomas, grade 3; and nonendometrioid adenocarcinomas), pelvic and paraaortic lymphadenectomy/lymph node sampling may be included and sometimes also omentectomy [2]. For endometrial cancers invading the cervical stroma (FIGO stage II), extended hysterectomy, BSO, and pelvic lymphadenectomy are recommended. For putative FIGO stage III (local or regional tumor spread) and IV (distant metastases and/or invasion of the bladder/bowel), surgical treatment is typically individualized consisting of surgical tumor resection including debulking of lymph nodes and metastatic lesions sometimes after neoadjuvant therapy [2].

Surgical FIGO stage is the single strongest prognostic factor in endometrial cancer with a significant decrease in disease-specific survival in patients with the higher stages. Reported figures on 5-year survival for the different FIGO stages are 90–96 % in stage IA (tumor confined to the uterus with tumor infiltrating <50 % of the myometrial wall), 78–87 % in stage 1B (tumor confined to the uterus with tumor infiltrating  $\geq$ 50 % of the myometrial wall), 48–56 % in stage II (tumor invading cervical stroma), 48–60 % in stage III (local or regional tumor spread), and ~20 % in stage IV (distant metastases and/or invasion of the bladder/bowel) [31, 32].

Final risk estimation based on postoperative assessment of hysterectomy specimen for histological subtype and grade, and presence of deep myometrial invasion, cervical stroma involvement and/or metastatic spread, guides the selection of presumed high-risk patients subjected to adjuvant chemoand/or radiotherapy [2].

# **Conventional Diagnostic Imaging for Preoperative Staging of Endometrial Cancer**

Preoperative imaging is an essential part of the diagnostic work-up in endometrial cancer and is pivotal to define a presumed FIGO stage (based on imaging findings) guiding the primary surgical treatment in addition to other biomarkers (Table 1). The diagnostic performances of preoperative imaging methods for the identification of deep myometrial invasion, cervical stroma invasion, and extrauterine disease including lymph node metastases preoperatively (Table 2) are critical if they are to safely guide a tailored surgical approach in order to avoid unnecessary invasive procedures in low-risk patients.

#### **Transvaginal Ultrasound**

TVU is typically performed by the treating gynecologist with the advantage of being readily available and with low costs. Valid ultrasound diagnostics is, however, inherently dependent on a skilled examiner being able to obtain representative images depicting the pathology of interest, and TVU may thus be especially prone to interobserver variation. The endometrial cancer tissue is typically depicted as hyper- or isoechoic relative to the surrounding myometrium (Fig. 1a) and cervical stroma invasion as thickened hyper- or isoechoic endometrium extending into the cervical canal and cervical stroma [33, 34, 35•]. The reported sensitivities (specificities) [accuracies]

Page 3 of 11 25

Biomarker	EUD (%)	Decrease in 5-year survival (%)		
		Preoperative biopsy	Hysterectomy specimens	
Non-endometrioid histology [1, 18-22]	50	23	40	
Grade 3 [19–22]	11-18	17	28	
Vascular invasion [21, 22]	20	NR	30	
Loss of ER/PR expression [18, 23, 24]	24–27	30	20-30	
P53 overexpression [25, 26]	23-49	21–38	30	
Aneuploidy [19, 27–30]	22–25	12–22	19	
	Non-endometrioid histology [1, 18–22] Grade 3 [19–22] Vascular invasion [21, 22] Loss of ER/PR expression [18, 23, 24] P53 overexpression [25, 26] Aneuploidy [19, 27–30]	Non-endometrioid histology [1, 18–22]       50         Grade 3 [19–22]       11–18         Vascular invasion [21, 22]       20         Loss of ER/PR expression [18, 23, 24]       24–27         P53 overexpression [25, 26]       23–49	Non-endometrioid histology [1, 18–22]       50       23         Grade 3 [19–22]       11–18       17         Vascular invasion [21, 22]       20       NR         Loss of ER/PR expression [18, 23, 24]       24–27       30         P53 overexpression [25, 26]       23–49       21–38         Aneuploidy [19, 27–30]       22–25       12–22	

References [18, 19] and [28] are prospective studies

EUD extra uterine disease including patients with lymph node metastases, NR not reported, ER estrogen receptor, PR progesterone receptor, P53 tumor protein p53

of TVU for the detection of deep myometrial invasion and cervical stroma invasion are 71–85 % (72–90 %) [72–84 %] and 29–93 % (92–94 %) [78–92 %], respectively (Table 2) [33, 34, 35•, 36, 37]. Due to the small field of view and limited depth of penetration using high-frequency vaginal ultrasound probes, TVU is not considered suited for valid assessment of pelvic and paraaortic lymph node metastases.

#### **Computed Tomography**

Contrast-enhanced (CE) CT of the thorax, abdomen, and pelvis is widely employed preoperatively for the detection of lymph node metastases and distant spread in endometrial cancer. The primary tumors, when visible at CE CT, are typically depicted as slightly hypodense relative to the surrounding contrast-enhancing myometrial tissue (Fig. 1b). For local staging, CE CT has long been considered inferior to MRI and TVU [6] due to lower soft-tissue contrast resolution at CT, and recent literature reporting diagnostic performance for local staging parameters of CE CT is thus scarce (Table 2). A recent study of 24 endometrial cancer patients comparing CE CT with PET/CE CT for detection of pelvic and paraaortic lymph node metastasis also showed significantly lower sensitivity of CE CT than that of PET/CE CT, with reported sensitivities for lymph node metastases of 29 and 57 %, respectively [39].

#### **Magnetic Resonance Imaging**

Pelvic MRI has long been established as a valuable imaging method in the preoperative staging of endometrial cancer [6, 44, 45]. Acquiring at least two T2-weighed sequences angled perpendicularly of the uterus is routinely performed; T1weighted series with intravenous contrast is also normally included in the protocol due to the reportedly better diagnostic performance of CE MRI for identification of deep myometrial invasion than that of non-contrast MRI [6, 45]. The optimal contrast timing for diagnosing deep myometrial invasion is  $\sim$ 2 min post contrast allowing the best discrimination between tumor tissue and the outer myometrial muscular layer [46].

Endometrial cancers are typically slightly hyperintense on T2-weighted images (Fig. 1c) and hypointense relative to the normal highly vascularized myometrium on CE T1 weighted images (Fig. 1d). The reported sensitivities (specificities) [accuracies] of CE MRI for the detection of deep myometrial invasion, cervical stroma invasion, and metastatic lymph nodes are 33–100 % (44–100 %) [58–100 %], 33–69 % (82–96 %) [46–89 %], and 17–80 % (88–100 %) [83–93 %], respectively, based on articles published in the last decade [37, 40, 41]. The broad range for these numbers on diagnostic performance illustrates that although MRI is considered one of the best imaging methods for preoperative staging in endometrial cancer, the diagnostic performance of CE MRI is still somewhat variable.

#### FDG PET-CT

Fluorodeoxyglucose (18F-FDG) PET-CT combines two imaging techniques visualizing both morphologic and metabolic tumor characteristics at the same time-point allowing coregistration of structural and functional data depicted in fused images (Fig. 1g, h). PET-CT is increasingly employed in the preoperative staging of many cancers, including gynecologic cancers [7•, 37, 43, 47, 48]. The most common radiotracer is FDG, a glucose analogue that preferentially accumulates in malignant tissue due to its higher rate of glycolysis. Due to limitations of spatial resolution, FDG PET-CT is, however, unlikely to replace TVU and MRI for assessing pelvic disease state for depth of myometrial and cervical stromal invasion.

For the detection of lymph node metastases and distant spread, FDG PET-CT reportedly outperforms TVU and MRI, thus representing a very promising preoperative imaging method to differentiate between patients that are unlikely to benefit from lymphadenectomy and those that may profit from the procedure [47, 49]. The reported sensitivities (specificities) [accuracies] of FDG PET-CT in the detection

Imaging method	Deep myo	Deep myometrial invasion	sion			Cervical str	Cervical stroma invasion	u			Metastatic	Metastatic lymph nodes	ş		
	Sens. (%)	Sens. (%) Spec. (%) Acc. (%) PPV (%) NPV (%) Sens. (%) Spec. (%) Acc. (%) PPV (%) NPV (%) Sens. (%) Spec. (%) Acc. (%) PPV (%)	Acc. (%)	(%) Add	NPV (%)	Sens. (%)	Spec. (%)	Acc. (%)	PPV (%)	NPV (%)	Sens. (%)	Spec. (%)	Acc. (%)	(%) Add	NPV (%)
TVU [33, 34, 35•, 36, 37] 71–85	71–85	72–90	72–84	51-79	83–88	29–93	92–94	78–92	48–72	82–98	NR	NR	NR	NR	NR
3D TVU [38]	93	83	85	68	97	88	NR	NR	NR	NR	NR	NR	NR	NR	NR
CE CT [6, 39] <sup>a</sup>	40 - 100	67 - 100	NR	NR	NR	47–71	100	NR	NR	NR	29	100	79	NR	NR
CE MRI [37, 40, 41]	33 - 100	44 - 100	58 - 100	51 - 60	68-89	33–69	82–96	46–89	36-63	8594	$17_{-80}$	88 - 100	83–93	38-100	8897
DW MRI [8, 40]	63 - 100	56 - 100	74–98	59-89	69–76	44–56	92–96	8688	56-64	90–92	38-86	92–97	87–94	46–63	92
USPIO MRI [42]	NR	NR	NR	NR	NR	NR	NR	NR	NR	NR	91 - 100	87–94	88-95	71–82	8288
FDG PET-CT [7•, 37, 43] 93	93	49	61	41	95	25-43	74–94	66-83	49–69	85-86	63-85	91–96	89–93	59-76	86-96
Acc. accuracy, CE contrast enhanced, CT computed tomography, DW diffusion weighted, FDG fluorodeoxyglucose, MRI magnetic resonance imaging, NPV negative predictive value, NR not reported, PET positron emission tomography, PPV positive predictive value, Sens. sensitivity, Spec. specificity, TVU transvaginal ultrasound, USPIO ultrasmall particles of iron oxide	enhanced, <i>C</i> phy, <i>PPV</i> pc	T computed sitive predic	tomography, tive value, t	, <i>DW</i> diffusi Sens. sensit	ion weighte ivity, Spec.	d, <i>FDG</i> fluo specificity, 2	rodeoxygluc TVU transva	ose, MRI m ginal ultrase	agnetic reso bund, USP	onance imag 10 ultrasmal	jing, <i>NPV</i> ne I particles o	gative predi f iron oxide	ictive value,	NR not repo	orted, PET

<sup>a</sup> Data for myometrial invasion and cervical stroma invasion apply to the 1988 FIGO (International Federation of Gynecology and Obstetrics) staging system

 Table 2
 Reported staging performance of conventional and novel imaging methods in endometrial cancer

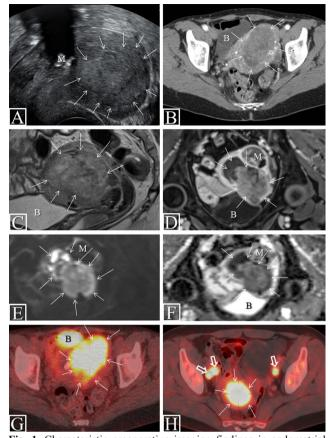

Fig. 1 Characteristic preoperative imaging findings in endometrial cancer. VUS (a) in patient with FIGO stage 1B (endometrioid, grade 2) depicting a large uterine tumor (arrows) with mixed echogenicity and signs of deep myometrial invasion. CE CT (b), sagittal T2 weighted MRI (c), axial CE T1-weighted MRI (d), axial DWI ( $b = 1000 \text{ s/mm}^2$ ) (e) with ADC map (f), and FDG PET-CT (g) in a patient with FIGO stage 1B (endometrioid, grade 3). The large uterine tumor (arrows), invading >50 % of the myometrial wall, is hypodense relative to the surrounding myometrium at CT (b), hyperintense at T2-weighted MRI (c), and hypointense at CE T1-weighted MRI. DWI shows tumor hyperintensity (e) with corresponding hypointensity on the ADC map (f; mean ADC value of  $0.54 \times 10^{-3}$  mm<sup>2</sup>/s), indicating restricted diffusion within the tumor. The same lesion is FDG avid at FDG PET-CT (g; SUVmax of 10.4). FDG PET-CT in patient with FIGO stage 3C2 (endometrioid, grade 3) (h) depicts large FDG avid tumor (SUVmax of 25.0) and three pelvic lymph node metastases (h, open arrows; SUVmax of 11.3). The bladder (b) normally appears FDG avid due to FDG secretion in the urine (g). Note the concomitant calcified myoma (m) seen at VUS (a) and the adjoining myoma (m) depicted at MRI (d-f) with no restricted diffusion; the myoma is thus easy to differentiate from the uterine tumor. ADC apparent diffusion coefficient, B bladder, CE contrast enhanced, CT computed tomography, DWI diffusion weighted imaging, FDG fluorodeoxyglucose, M myoma, MRI magnetic resonance imaging, PET positron emission tomography, SUV standard uptake value, VUS vaginal ultrasound

of lymph node metastases are 74–85 % (91–96 %) [89–93 %] (Table 2) [7•, 37, 43]. The ability to correctly identify metastatic lymph nodes is, however, largely affected by lymph node size; node-based sensitivities of 100, 67, and 13 % in metastatic nodes  $\geq 10$ , 5–9, and  $\leq 4$  mm, respectively, were reported in uterine cancers [50].

# Novel Imaging Methods for Preoperative Staging of Endometrial Cancer

Current intensive research efforts on novel imaging techniques as well as new contrast agents or tracers may provide improved imaging methods potentially enabling more accurate depiction of tumor extent and better detection of metastatic disease in endometrial cancer.

# 3D US

Three-dimensional (3D) ultrasound technology allows acquisition of ultrasound images from an organ or tissue of interest that may be reconstructed in any desired plane. This allows further analysis including virtual navigation and 3D ultrasound volume calculations of e.g., tumor volume [51]. The reported diagnostic performance of 3D ultrasound for assessment of deep myometrial invasion was quite promising in a study by Alcazar on endometrial cancer (n=96) reporting a sensitivity (specificity) [accuracy] of 93 % (82 %) [85 %] [38]. Interestingly, applying a cut-off for the shortest tumor-free distance to serosa of  $\leq 9$  mm yielded a corresponding sensitivity (specificity) [accuracy] of 100 % (61 %) [72 %] for prediction of deep myometrial invasion [38].

#### **DW MRI**

Diffusion weighted (DW) MRI is a functional imaging technique whereby contrast is derived from the random motion of water molecules [40]. Restricted diffusion of water molecules in the tissue is depicted as hyperintense on the high b value DW images (Fig. 1e) with corresponding hypointensity on the apparent diffusion coefficient (ADC) map (Fig. 1f). The diffusion property of the tumors is considered a surrogate marker for tumor cellularity as intact cells constitute a barrier to water diffusion [52]. Endometrial cancers typically exhibit restricted diffusion (Fig. 1e, f) with reported mean tumor ADC values in the range of  $0.75-0.97 \times 10^{-3}$  mm<sup>2</sup>/s, being significantly lower than that reported for benign uterine lesions (1.21- $1.76 \times 10^{-3}$  mm<sup>2</sup>/s) and normal endometrium/myometrium  $(1.52-1.71 \times 10^{-3} \text{ mm}^2/\text{s})$  [40]. The reported diagnostic performance of DW MRI for preoperative staging parameters in endometrial cancer is in the range of those reported for CE MRI (Table 1) [8, 40], and it has been advocated that CE MRI may be safely omitted when including DW MRI in patients in whom MRI contrast agents are contraindicated [53].

# MRI with Lymph Node-Specific Contrast Agent

The use of lymph node-specific contrast agent based on ultrasmall particles of iron oxide (USPIO) has been shown to dramatically improve the diagnostic performance of MRI for the detection of metastatic lymph nodes in endometrial and cervical cancer with reported sensitivity (specificity) [accuracy] of 91-100 % (87–94 %) [88–95 %] [42]. However, this contrast agent has unfortunately been withdrawn by the manufacturer pending further validation before potential implementation in the clinic.

# Potential Imaging Biomarkers in Endometrial Cancer

A biomarker is defined as a "characteristic that is objectively measured and evaluated as an indicator of normal biologic processes, pathogenic processes, or pharmacologic responses to a therapeutic intervention" [54]. Conventional imaging and novel functional imaging methods may be employed to visualize and quantify tumor extent as well as microstructural and functional tumor characteristics that are closely linked to clinical phenotype and histomorphological biomarkers. These imaging findings may serve as imaging biomarkers that may potentially aid to improve risk stratification and to tailor therapeutic strategy in endometrial cancer (Table 3).

#### **Tumor Size**

Pretherapeutic conventional imaging may yield clinically relevant information regarding primary tumor size (Table 2) [35•, 55, 60•, 61, 62]. The unfavorable prognostic impact of large tumor size in endometrial cancers is consistently supported by both in vivo and ex vivo studies [61-65], but optimal cut-off values for tumor size, based on preoperative imaging, for identification of high-risk patients are yet to be defined. A recent study of preoperative MRI in endometrial cancer patients found that anterioposterior (AP) tumor diameter >2 cm and craniocaudal (CC) tumor diameter >4 cm significantly predicted deep myometrial invasion and lymph node metastases, respectively; and that both tumor size parameters were significantly associated with reduced recurrence and progression-free survival [60•]. Similarly, volume index (defined as products of maximum AP, transverse (TV), and CC tumor diameters) >36 at preoperative MRI was reportedly associated with lymph node metastases [62] and dismal prognosis [61] in endometrial cancer. In line with this, tumor-free distance to serosa (TFD) ≤9 mm at TVU predicts deep myometrial invasion in endometrial cancer [38].

# Transvaginal Ultrasound Tumor Echogenicity and Doppler Parameters

Tumor echogenicity at preoperative TVU may provide additional information relevant for stage and prognosis in endometrial cancer. Mixed or hypoechoic tumors are reportedly more frequent in patients with deep myometrial invasion and in grade 3 tumors [11], and non-regular endometrial–

Table 3	Potential	preoperative	imaging	biomarkers	in en	dometrial c	ancer
---------	-----------	--------------	---------	------------	-------	-------------	-------

Imaging modality and/or parameter	Imaging characteristics of primary tumor predicting DMI and/or LNM and/or aggressive disease	Possible link between imaging biomarker and tumor pathophysiology	Proposed tumor cut-offs for risk stratification
TVU			
Echogenicity	Mixed or hypoechoic tumor predict DMI [11] Non-regular endometrial—myometrial borders [35•]	Tumor heterogeneity and altered tumoral texture	NR
Doppler parameters	High color score [11], low resistive index, and high peak systolic velocity [12], high VI [55]	Disorganized angiogenesis with altered tumoral blood flow	VI >7 for DMI and VI >10 for grade 3 tumors [55]
MRI			
ADC value (based on DW MRI)	Low ADCmean predicts DMI [8], high ADCq <sup>a</sup> predicts DMI and LNM [13], and low ADCmin predicts aggressive disease [14]	Increased cellularity and intratumor heterogeneity of water movement	ADCmean < 0.75 for DMI [8] ADCmin < 0.66 for recurrence [14]
Blood flow (based on DCE-MRI)	Low tumor blood flow predicts reduced recurrence/ progression-free survival [9•, 10]	Tumor hypoxia due to disorganized angiogenesis [9•]	NR
FDG PET-CT			
Metabolic parameters: SUVmax, SUVmean, MTV, and TLG	High tumor SUVmax, SUVmean, MTV, and TLG predict DMI, LNM, and poor prognosis [7•, 15•, 16, 17, 56, 57•, 58, 59]	Increasing metabolic activity of malignant tumors	MTV > 20 for DMI and MTV > 30 for LNM [7•] SUVmax > 9 [56] and >18 [17] and MTV > 9 and TLG > 70 [16] for high-risk MTV > 17 and TLG > 56 for recurrence [57•]
Tumor size (all imaging modalities)	Large tumor diameters and large tumor volume [7•, 16, 35•, 55, 57•, 60•, 61, 62]	Increased metastatic potential of large tumors	Volume index <sup>b</sup> > 36 for LNM [62] and poor prognosis [61] AP diameter >2 cm for DMI and CC diameter >4 cm for LNM [60•] TFD ≤9 mm for DMI [38]

*ADC* apparent diffusion coefficient ( $10^{-3}$  mm<sup>2</sup>/s), *AP* anterioposterior, *CC* craniocaudal, *DCE* dynamic contrast enhanced, *DMI* deep myometrial invasion, *DW* diffusion weighted, *FDG* fluorodeoxyglucose, *LNM* lymph node metastases, *MRI* magnetic resonance imaging, *MTV* metabolic tumor volume (mL), *NR* not reported, *PET* positron emission tomography, *SUV* standard uptake value, *TFD* tumor-free distance to serosa, *TLG* total lesion glycolysis (g), *TV* transverse, *TVU* transvaginal ultrasound, *VI* vascularization index (%)

<sup>a</sup> ADCq is defined as the difference in ADC between the 25th and the 75th percentile voxel in one lesion [13]

<sup>b</sup> Volume index is defined as products of maximum anterioposterior (AP), transverse (TV), and craniocaudal (CC) diameters (cm) [62]

myometrial border at TVU also predicts deep myometrial invasion [11, 35•]. Doppler parameters characterizing the vascular tumor morphology may also be linked to stage and grade. High color score and vascularization index (VI) are reportedly more frequent in tumors with deep myometrial invasion and in grade 3 tumors [11, 55]. One study proposed cut-offs for the vascularization index for the prediction of deep myometrial invasion and grade 3 tumors of VI >7 and VI >10 %, respectively [55].

#### **ADC Measurements Reflecting Tumor Microstructure**

DW MRI with measurements of tumor ADC values may provide additional information about tumor microstructure with potential relevance for staging and prediction of aggressive disease. Low mean tumor ADC value is associated with deep myometrial invasion [8]. Interestingly, high ADCq (defined as the difference in ADC between the 25th and the 75th percentile voxel in one lesion), putatively reflecting high intratumor heterogeneity of water movement, is associated with deep myometrial invasion, cervical involvement, lymph node metastases, and lymphovascular space invasion [13]. Similarly, minimum ADC value (ADCmin) of the primary tumor is reportedly lower in patients with deep myometrial invasion, cervical involvement, and lymph node metastases, and in patients with grade 3 endometrioid subtype [14]. Furthermore, ADCmin significantly predicted reduced disease-free survival, also after adjusting for FIGO stage [14], suggesting that tumor ADC measurements may potentially yield additional prognostic information aiding in risk stratification when selecting patients for adjuvant treatment.

# DCE-MRI Parameters Reflecting Tumor Microvasculature

Dynamic contrast-enhanced (DCE) MRI is a novel functional imaging technique allowing quantitative assessment of tissue perfusion and vascular permeability, enabling characterization of tumor microvasculature and the angiogenic profile of tumor tissue in vivo [66]. Recent findings suggest that DCE-MRI tumor parameters are significantly linked to specific clinical and histological phenotypes in endometrial cancer [9•, 10]. Low tumor Fb (blood flow) and high tumor E (extraction fraction; reflecting capillary leakage) predict reduced recurrence/progression-free survival and are more frequent in non-endometrioid tumors [10]. Interestingly, Fb is also reportedly inversely correlated to the expression of prognostic immunohistochemical markers reflecting microvascular proliferation [9•]. Tumor hypoxia, which is a characteristic feature of various solid tumors and believed to promote tumor progression and resistance to therapy [67, 68], may thus play a pivotal role in the pathogenic mechanisms leading to tumor growth and metastatic spread, in endometrial cancer.

#### FDG PET-CT Parameters Reflecting Tumor Metabolism

Paralleling the well-documented feasibility of FDG PET-CT for detection of lymph node metastases in endometrial cancer, the potential value of FDG PETspecific quantitative tumor parameters for predicting clinical and histologic tumor characteristics in endometrial cancer has been increasingly explored [7•, 15•, 16, 17, 56, 57•, 58, 59, 69]. Tumor maximum standard uptake value (SUVmax) is the most frequently reported PET parameter; SUVmax representing the value of the voxel with the highest SUV within the drawn volume of interest (VOI) putatively represents tumor tissue (Fig. 1g, h) [7•]. The VOI is typically manually drawn using prespecified thresholds for SUV (e.g., SUV > 2.5) of voxels to be included in the VOI, and metabolic tumor volume (MTV) and mean SUV (SUVmean) are calculated in this VOI. Total lesion glycolysis (TLG), which is derived from SUVmean and MTV  $(TLG = SUVmean \times MTV)$ , represents a measure of total viable tumor cells within the tumor, and TLG is increasingly reported in studies on endometrial cancer [7•, 16, 57•, 70].

High-tumor SUVmax, SUVmean, MTV, and TLG are uniformly reported to predict deep myometrial invasion, cervical stroma invasion, lymph node metastases, and poor prognosis in endometrial cancer [7•, 15•, 16, 17, 56, 57•, 58, 59, 69]. The proposed cut-offs for these parameters to identify high-risk patients have, however, a relatively wide range in the literature: for SUVmax >9-18 [17, 56], for MTV >9-30 mL [7•, 16, 57•], and for TLG >56-70 g [16, 57•] (Table 3). This variation in proposed cut-offs for predicting high-risk phenotype may be due to dissimilar patient cohorts and lack of standardization of imaging protocols and post-processing methods (e.g., manual ROI placement and different threshold for SUV to be included in the MTV) in the studies. Thus, further studies are needed to validate and better standardize metabolic imaging parameters including optimized thresholds for risk stratification for potential clinical use.

### In Vivo MR Spectroscopy

In vivo MR spectroscopy (MRS) is a method to obtain biochemical information non-invasively from biological tissue. Within a selected volume of interest, typically tumor tissue, signals from chemical nuclei in the tissue are registered; the most commonly used nuclei are protons (hydrogen). MRS has long been established as a valuable adjunct to conventional MRI in the assessment of various tumors, e.g., tumors in the brain, prostate, and breast [71]. Studies on MRS in endometrial cancer are scarce, but some studies have reported increased signals from choline in endometrial cancer tumors [72–75]. Interestingly, a recent study found that the choline/ water ratio increased with increasing tumor stage and large tumor size in endometrial cancer [74]. Furthermore, another choline-derived parameter, choline signal to noise ratio (ChoSNR), is reportedly significantly higher in type 2 endometrial cancers than that in type 1 endometrial cancer [75]. Altered choline profile in endometrial cancer has also been demonstrated using high-resolution magic angle spinning (HR-MAS) <sup>1</sup>H nuclear magnetic resonance (NMR) techniques on endometrial cancer biopsies [76], confirming the central role of choline in the metabolic rearrangements subsequent to malignant transformation in endometrial cancer. The potential value of choline as biomarker based on in vivo MRS or HR-MAS of biopsies in endometrial cancer is, however, largely unknown.

#### **Textural Imaging Features**

Texture analysis is an image post-processing technique analyzing a set of quantified metrics to assess the spatial arrangements of densities/intensities in a volume of interest. Quantitative measures of image heterogeneity have been shown to be closely linked to tissue markers of heterogeneity, hypoxia, and angiogenesis and have also been shown to predict survival for various cancers [77]. Whether texture analysis of VUS, CT, MRI, and PET may provide imaging biomarkers in endometrial cancer is not yet established.

#### **Novel PET Tracers**

A wide range of novel PET radiotracers is currently being developed with the aim of imaging relevant biological processes and molecular targets in clinical oncology [78]. However, there is currently very limited experience with the use of these novel tracers in endometrial cancer. PET imaging of endometrial cancer with tracers specific for e.g., hypoxia, cell proliferation, amino acid metabolism, angiogenesis, apoptosis, blood flow, fatty acid metabolism, or estrogen receptors may, however, lead to increased understanding of the biologic processes relevant for tumor progression and metastatic spread in endometrial cancer, and will be particularly interesting to explore as predictive markers sequentially during treatment with targeted and novel therapeutics for early signs of response. Still, the implementation of novel PET tracers in endometrial cancer is largely awaited.

# Interobserver Agreement for Preoperative Staging and Reproducibility of Imaging Biomarkers

High interobserver agreement is crucial for evaluating the usefulness of a diagnostic test, and the interobserver agreement should ideally be systematically evaluated before introduction of the test in the clinic. Quite variable interobserver agreement for the evaluation of deep myometrial invasion by VUS has been observed both among ultrasound experts and among general gynecologists with reported kappa values of 0.24-0.81 and 0.26-0.71, respectively [79]. For VUS assessment of cervical stroma invasion, the interobserver agreement was also variable, however, with significantly better agreement reported for ultrasound experts (kappa values of 0.35-0.77) than for general gynecologists (kappa values of 0.05-0.75) [79]. Varying interobserver agreement is also observed at MRI for the evaluation of deep myometrial invasion, cervical stroma invasion, and lymph node metastases with reported kappa values of 0.16-0.91, 0.46-0.77, and 0.36-0.74, respectively [8, 41, 80, 81].

The reproducibility of tumor measurements that may be used as potential imaging biomarkers should be thoroughly assessed prior to implementation in the clinic, and the interobserver agreement for these measurements should ideally be very good to warrant inclusion in risk stratification models. VUS measurements of tumor-free distance (TFD) to serosa in endometrial cancer reportedly yield very good interobserver agreement with ICC of 0.91 [38]. For tumor size measurements at MRI, the reported interobserver agreement is also very good with ICC of 0.78-0.85 [60•], and tumor ADC value measurements seem also quite robust with an ICC of 0.60 [8]. Reported ICC for measurements of SUVmax, SUVmean, MTV, and TLG in endometrial cancer is 0.98, 0.87, 0.56, and 0.57, respectively [7•]. The moderate agreement observed for MTV and TLG measurements may be due to the subjective steps involved in the manual placement of the VOI for estimation of MTV and TLG.

### Conclusions

Preoperative imaging is crucial in order to enable tailored surgical procedure in endometrial cancer. Whereas TVU and/or pelvic MRI are preferred for the assessment of local pelvic tumor extent, PET-CT and/or CT may improve the detection of lymph node metastases and distant spread. All imaging methods are, however, hampered by non-perfect accuracies for the staging parameters and limitations in reproducibility. Novel structural and functional imaging techniques, visualizing microstructural and functional tumor characteristics, may be closely linked to clinical phenotype, tumor stage, and tumor biologic characteristics in endometrial cancer. Such characteristics based on novel imaging techniques may thus serve as future imaging biomarkers in endometrial cancer. Importantly, potential new imaging biomarkers should be thoroughly assessed for reproducibility and studied in relation to currently standardly applied preoperative biomarkers from e.g., endometrial biopsies, also documented to be hampered by non-perfect accuracies in predicting disease spread and poor outcome, and with well-documented limitations in reproducibility. The potential added value from novel imaging technique will need to be explored in the context of the currently applied state of the art methods for preoperative risk assessment to tailor endometrial carcinoma treatment, also assessing costs and benefits for different approaches to elucidate potential clinical benefit from advanced imaging methods implemented in clinical care.

Acknowledgments We thank Dr. Michal Zikán, Charles University in Prague, Czech Republic, for providing the vaginal ultrasound image in the figure. Bergen Research Foundation, the Western Norway Regional Health Authority, Norwegian Research Council, the University of Bergen, the Meltzer Foundation, the Norwegian Cancer Society, and MedViz (www.medviz.uib.no) are also thanked for their support.

#### **Compliance with Ethical Standards**

**Conflict of Interest** Ingfrid S. Haldorsen and Helga B. Salvesen declare that they have no conflict of interest.

Human and Animal Rights and Informed Consent This article does not contain any studies with human or animal subjects performed by any of the authors. Examples of diagnostic MR and PET images in the figure are a part of the standard diagnostic work-up for consenting endometrial cancer patients treated at Haukeland University Hospital.

**Open Access** This article is distributed under the terms of the Creative Commons Attribution 4.0 International License (http:// creativecommons.org/licenses/by/4.0/), which permits unrestricted use, distribution, and reproduction in any medium, provided you give appropriate credit to the original author(s) and the source, provide a link to the Creative Commons license, and indicate if changes were made.

#### References

Papers of particular interest, published recently, have been highlighted as:

- · Of importance
- Amant F, Moerman P, Neven P, Timmerman D, Van LE, Vergote I. Endometrial cancer. Lancet. 2005;366(9484):491–505.
- Salvesen HB, Haldorsen IS, Trovik J. Markers for individualised therapy in endometrial carcinoma. Lancet Oncol. 2012;13(8): e353–61.
- Creasman WT, Odicino F, Maisonneuve P, Quinn MA, Beller U, Benedet JL, et al. Carcinoma of the corpus uteri. FIGO 6th annual report on the results of treatment in gynecological cancer. Int J Gynaecol Obstet. 2006;95 Suppl 1:S105–43.

- Oza AM, Elit L, Tsao MS, Kamel-Reid S, Biagi J, Provencher DM, et al. Phase II study of temsirolimus in women with recurrent or metastatic endometrial cancer: a trial of the NCIC Clinical Trials Group. J Clin Oncol. 2011;29(24):3278–85.
- Pecorelli S. Revised FIGO staging for carcinoma of the vulva, cervix, and endometrium. Int J Gynaecol Obstet. 2009;105(2): 103–4.
- Kinkel K, Kaji Y, Yu KK, Segal MR, Lu Y, Powell CB, et al. Radiologic staging in patients with endometrial cancer: a metaanalysis. Radiology. 1999;212(3):711–8.
- 7.• Husby JA, Reitan BC, Biermann M, Trovik J, Bjorge L, Magnussen IJ, et al. Metabolic tumor volume on 18F-FDG PET/CT improves preoperative identification of high-risk endometrial carcinoma patients. J Nucl Med. 2015;56(8):1191–8. MTV was found to predict deep myometrial invasion and lymph node metastases when adjusting for high-risk based on preoperative endometrial biopsy. The authors propose cut-offs for MTV for better preoperative prediction of deep myometrial invasion and lymph node metastases in endometrial cancer.
- Husby JA, Salvesen OO, Magnussen IJ, Trovik J, Bjorge L, Salvesen HB, et al. Tumour apparent diffusion coefficient is associated with depth of myometrial invasion and is negatively correlated to tumour volume in endometrial carcinomas. Clin Radiol. 2015;70(5):487–94.
- 9.• Haldorsen IS, Stefansson I, Gruner R, Husby JA, Magnussen IJ, Werner HM, et al. Increased microvascular proliferation is negatively correlated to tumour blood flow and is associated with unfavourable outcome in endometrial carcinomas. Br J Cancer. 2014;110(1):107–14. Preoperative low tumor blood flow (based on DCE-MRI) was found to be associated with dismal prognosis and was negatively correlated to microvascular proliferation in tumor specimen of endometrial cancer patients. It is suggested that tumor hypoxia may be a driving factor associated with progression and metastatic spread in endometrial cancer.
- Haldorsen IS, Gruner R, Husby JA, Magnussen IJ, Werner HM, Salvesen OO, et al. Dynamic contrast-enhanced MRI in endometrial carcinoma identifies patients at increased risk of recurrence. Eur Radiol. 2013;23(10):2916–25.
- Epstein E, Van HC, Mascilini F, Masback A, Kannisto P, Ameye L, et al. Gray-scale and color Doppler ultrasound characteristics of endometrial cancer in relation to stage, grade and tumor size. Ultrasound Obstet Gynecol. 2011;38(5):586–93.
- Alcazar JL, Galan MJ, Jurado M, Lopez-Garcia G. Intratumoral blood flow analysis in endometrial carcinoma: correlation with tumor characteristics and risk for recurrence. Gynecol Oncol. 2002;84(2):258–62.
- Cao K, Gao M, Sun YS, Li YL, Sun Y, Gao YN, et al. Apparent diffusion coefficient of diffusion weighted MRI in endometrial carcinoma—relationship with local invasiveness. Eur J Radiol. 2012;81(8):1926–30.
- Nakamura K, Imafuku N, Nishida T, Niwa I, Joja I, Hongo A, et al. Measurement of the minimum apparent diffusion coefficient (ADCmin) of the primary tumor and CA125 are predictive of disease recurrence for patients with endometrial cancer. Gynecol Oncol. 2012;124(2):335–9.
- 15.• Antonsen SL, Loft A, Fisker R, Nielsen AL, Andersen ES, Hogdall E, et al. SUVmax of (18)FDG PET/CT as a predictor of high-risk endometrial cancer patients. Gynecol Oncol. 2013;129(2):298–303. PET-CT had better diagnostic performance than that of MRI or VUS for preoperative staging of lymph node metastases in a large multicenter study of endometrial cancer.
- Kitajima K, Suenaga Y, Ueno Y, Maeda T, Ebina Y, Yamada H, et al. Preoperative risk stratification using metabolic parameters of (18)F-FDG PET/CT in patients with endometrial cancer. Eur J Nucl Med Mol Imaging. 2015;42(8):1268–75.

- 17. Walentowicz-Sadlecka M, Malkowski B, Walentowicz P, Sadlecki P, Marszalek A, Pietrzak T, et al. The preoperative maximum standardized uptake value measured by 18F-FDG PET/CT as an independent prognostic factor of overall survival in endometrial cancer patients. Biomed Res Int. 2014;2014234813.
- Trovik J, Wik E, Werner HM, Krakstad C, Helland H, Vandenput I, et al. Hormone receptor loss in endometrial carcinoma curettage predicts lymph node metastasis and poor outcome in prospective multicentre trial. Eur J Cancer. 2013;49(16):3431–41.
- Njolstad TS, Trovik J, Hveem TS, Kjaereng ML, Kildal W, Pradhan M, et al. DNA ploidy in curettage specimens identifies high-risk patients and lymph node metastasis in endometrial cancer. Br J Cancer. 2015;112(10):1656–64.
- Mariani A, Sebo TJ, Katzmann JA, Keeney GL, Roche PC, Lesnick TG, et al. Pretreatment assessment of prognostic indicators in endometrial cancer. Am J Obstet Gynecol. 2000;182(6):1535–44.
- Stefansson IM, Salvesen HB, Immervoll H, Akslen LA. Prognostic impact of histological grade and vascular invasion compared with tumour cell proliferation in endometrial carcinoma of endometrioid type. Histopathology. 2004;44(5):472–9.
- Creasman WT, Morrow CP, Bundy BN, Homesley HD, Graham JE, Heller PB. Surgical pathologic spread patterns of endometrial cancer. A Gynecologic Oncology Group Study. Cancer. 1987;60(8 Suppl):2035–41.
- Tangen IL, Werner HM, Berg A, Halle MK, Kusonmano K, Trovik J, et al. Loss of progesterone receptor links to high proliferation and increases from primary to metastatic endometrial cancer lesions. Eur J Cancer. 2014;50(17):3003–10.
- Creasman WT. Prognostic significance of hormone receptors in endometrial cancer. Cancer. 1993;71(4 Suppl):1467–70.
- Engelsen IB, Stefansson I, Akslen LA, Salvesen HB. Pathologic expression of p53 or p16 in preoperative curettage specimens identifies high-risk endometrial carcinomas. Am J Obstet Gynecol. 2006;195(4):979–86.
- Salvesen HB, Iversen OE, Akslen LA. Prognostic significance of angiogenesis and Ki-67, p53, and p21 expression: a populationbased endometrial carcinoma study. J Clin Oncol. 1999;17(5): 1382–90.
- Silverman MB, Roche PC, Kho RM, Keeney GL, Li H, Podratz KC. Molecular and cytokinetic pretreatment risk assessment in endometrial carcinoma. Gynecol Oncol. 2000;77(1):1–7.
- Wik E, Trovik J, Iversen OE, Engelsen IB, Stefansson IM, Vestrheim LC, et al. Deoxyribonucleic acid ploidy in endometrial carcinoma: a reproducible and valid prognostic marker in a routine diagnostic setting. Am J Obstet Gynecol. 2009;201(6):603–7.
- 29. Susini T, Amunni G, Molino C, Carriero C, Rapi S, Branconi F, et al. Ten-year results of a prospective study on the prognostic role of ploidy in endometrial carcinoma: dNA aneuploidy identifies high-risk cases among the so-called 'low-risk' patients with well and moderately differentiated tumors. Cancer. 2007;109(5): 882–90.
- Pradhan M, Abeler VM, Danielsen HE, Sandstad B, Trope CG, Kristensen GB, et al. Prognostic importance of DNA ploidy and DNA index in stage I and II endometrioid adenocarcinoma of the endometrium. Ann Oncol. 2012;23(5):1178–84.
- Werner HM, Trovik J, Marcickiewicz J, Tingulstad S, Staff AC, Amant F, et al. Revision of FIGO surgical staging in 2009 for endometrial cancer validates to improve risk stratification. Gynecol Oncol. 2012;125(1):103–8.
- 32. Lewin SN, Herzog TJ, Barrena Medel NI, Deutsch I, Burke WM, Sun X, et al. Comparative performance of the 2009 International Federation of Gynecology and Obstetrics' staging system for uterine corpus cancer. Obstet Gynecol. 2010;116(5):1141–9.
- Savelli L, Ceccarini M, Ludovisi M, Fruscella E, De Iaco PA, Salizzoni E, et al. Preoperative local staging of endometrial cancer:

transvaginal sonography vs. magnetic resonance imaging. Ultrasound Obstet Gynecol. 2008;31(5):560–6.

- Alcazar JL, Pineda L, Martinez-Astorquiza CT, Orozco R, Utrilla-Layna J, Juez L, et al. Transvaginal/transrectal ultrasound for assessing myometrial invasion in endometrial cancer: a comparison of six different approaches. J Gynecol Oncol. 2015;26(3):201–7.
- 35.• Fischerova D, Fruhauf F, Zikan M, Pinkavova I, Kocian R, Dundr P, et al. Factors affecting sonographic preoperative local staging of endometrial cancer. Ultrasound Obstet Gynecol. 2014;43(5):575–85. Large preoperative tumor size at VUS predicts deep myometrial invasion and iso- or hypoechoic tumors are also associated with deep myometrial invasion.
- Alcazar JL, Orozco R, Martinez-Astorquiza CT, Juez L, Utrilla-Layna J, Minguez JA, et al. Transvaginal ultrasound for preoperative assessment of myometrial invasion in patients with endometrial cancer: a systematic review and meta-analysis. Ultrasound Obstet Gynecol. 2015.
- Antonsen SL, Jensen LN, Loft A, Berthelsen AK, Costa J, Tabor A, et al. MRI, PET/CT and ultrasound in the preoperative staging of endometrial cancer—a multicenter prospective comparative study. Gynecol Oncol. 2013;128(2):300–8.
- Alcazar JL, Galvan R, Albela S, Martinez S, Pahisa J, Jurado M, et al. Assessing myometrial infiltration by endometrial cancer: uterine virtual navigation with three-dimensional US. Radiology. 2009;250(3):776–83.
- Kitajima K, Suzuki K, Senda M, Kita M, Nakamoto Y, Sakamoto S, et al. Preoperative nodal staging of uterine cancer: is contrastenhanced PET/CT more accurate than non-enhanced PET/CT or enhanced CT alone? Ann Nucl Med. 2011;25(7):511–9.
- Haldorsen IS, Salvesen HB. Staging of endometrial carcinomas with MRI using traditional and novel MRI techniques. Clin Radiol. 2012;67(1):2–12.
- Haldorsen IS, Husby JA, Werner HM, Magnussen IJ, Rorvik J, Helland H, et al. Standard 1.5-T MRI of endometrial carcinomas: modest agreement between radiologists. Eur Radiol. 2012;22(7): 1601–11.
- 42. Rockall AG, Sohaib SA, Harisinghani MG, Babar SA, Singh N, Jeyarajah AR, et al. Diagnostic performance of nanoparticleenhanced magnetic resonance imaging in the diagnosis of lymph node metastases in patients with endometrial and cervical cancer. J Clin Oncol. 2005;23(12):2813–21.
- 43. Chang MC, Chen JH, Liang JA, Yang KT, Cheng KY, Kao CH. 18F-FDG PET or PET/CT for detection of metastatic lymph nodes in patients with endometrial cancer: a systematic review and metaanalysis. Eur J Radiol. 2012;81(11):3511–7.
- Frei KA, Kinkel K. Staging endometrial cancer: role of magnetic resonance imaging. J Magn Reson Imaging. 2001;13(6):850–5.
- 45. Kinkel K, Forstner R, Danza FM, Oleaga L, Cunha TM, Bergman A, et al. Staging of endometrial cancer with MRI: guidelines of the European Society of Urogenital Imaging. Eur Radiol. 2009;19(7): 1565–74.
- 46. Sala E, Crawford R, Senior E, Shaw A, Simcock B, Vrotsou K, et al. Added value of dynamic contrast-enhanced magnetic resonance imaging in predicting advanced stage disease in patients with endometrial carcinoma. Int J Gynecol Cancer. 2009;19(1):141–6.
- Grant P, Sakellis C, Jacene HA. Gynecologic oncologic imaging with PET/CT. Semin Nucl Med. 2014;44(6):461–78.
- Basu S, Li G, Alavi A. PET and PET-CT imaging of gynecological malignancies: present role and future promise. Expert Rev Anticancer Ther. 2009;9(1):75–96.
- Todo Y, Kato H, Kaneuchi M, Watari H, Takeda M, Sakuragi N. Survival effect of para-aortic lymphadenectomy in endometrial cancer (SEPAL study): a retrospective cohort analysis. Lancet. 2010;375(9721):1165–72.
- 50. Kitajima K, Murakami K, Yamasaki E, Kaji Y, Sugimura K. Accuracy of integrated FDG-PET/contrast-enhanced CT in

detecting pelvic and paraaortic lymph node metastasis in patients with uterine cancer. Eur Radiol. 2009;19(6):1529–36.

- Alcazar JL, Jurado M. Three-dimensional ultrasound for assessing women with gynecological cancer: a systematic review. Gynecol Oncol. 2011;120(3):340–6.
- Whittaker CS, Coady A, Culver L, Rustin G, Padwick M, Padhani AR. Diffusion-weighted MR imaging of female pelvic tumors: a pictorial review. Radiographics. 2009;29(3):759–74.
- Lin G, Ng KK, Chang CJ, Wang JJ, Ho KC, Yen TC, et al. Myometrial invasion in endometrial cancer: diagnostic accuracy of diffusion-weighted 3.0-T MR imaging—initial experience. Radiology. 2009;250(3):784–92.
- Biomarkers and surrogate endpoints: preferred definitions and conceptual framework. Clin Pharmacol Ther. 2001;69(3):89–95.
- Galvan R, Merce L, Jurado M, Minguez JA, Lopez-Garcia G, Alcazar JL. Three-dimensional power Doppler angiography in endometrial cancer: correlation with tumor characteristics. Ultrasound Obstet Gynecol. 2010;35(6):723–9.
- Lee HJ, Ahn BC, Hong CM, Song BI, Kim HW, Kang S, et al. Preoperative risk stratification using (18)F-FDG PET/CT in women with endometrial cancer. Nuklearmedizin. 2011;50(5):204–13.
- 57.• Shim SH, Kim DY, Lee DY, Lee SW, Park JY, Lee JJ, et al. Metabolic tumour volume and total lesion glycolysis, measured using preoperative 18F-FDG PET/CT, predict the recurrence of endometrial cancer. BJOG. 2014;121(9):1097–106. Preoperative MTV and TLG were found to be independent prognostic factors in endometrial cancer, and the authors propose cut-offs for MTV and TLG for risk stratification.
- Nakamura K, Hongo A, Kodama J, Hiramatsu Y. The measurement of SUVmax of the primary tumor is predictive of prognosis for patients with endometrial cancer. Gynecol Oncol. 2011;123(1):82–7.
- Crivellaro C, Signorelli M, Guerra L, De PE, Pirovano C, Fruscio R, et al. Tailoring systematic lymphadenectomy in high-risk clinical early stage endometrial cancer: the role of 18F-FDG PET/CT. Gynecol Oncol. 2013;130(2):306–11.
- 60.• Ytre-Hauge S, Husby JA, Magnussen IJ, Werner HM, Salvesen OO, Bjorge L, et al. Preoperative tumor size at MRI predicts deep myometrial invasion, lymph node metastases, and patient outcome in endometrial carcinomas. Int J Gynecol Cancer. 2015;25(3):459–66. Preoperative tumor size at MRI is a strong prognostic factor in endometrial cancer, and cut-offs for tumor diameter are proposed to predict deep myometrial invasion, lymph node metastases and dismal prognosis.
- Todo Y, Watari H, Okamoto K, Hareyama H, Minobe S, Kato H, et al. Tumor volume successively reflects the state of disease progression in endometrial cancer. Gynecol Oncol. 2013;129(3):472–7.
- Todo Y, Choi HJ, Kang S, Kim JW, Nam JH, Watari H, et al. Clinical significance of tumor volume in endometrial cancer: a Japan-Korea cooperative study. Gynecol Oncol. 2013;131(2): 294–8.
- Shah C, Johnson EB, Everett E, Tamimi H, Greer B, Swisher E, et al. Does size matter? Tumor size and morphology as predictors of nodal status and recurrence in endometrial cancer. Gynecol Oncol. 2005;99(3):564–70.
- 64. Chattopadhyay S, Cross P, Nayar A, Galaal K, Naik R. Tumor size: a better independent predictor of distant failure and death than depth of myometrial invasion in International Federation of Gynecology and Obstetrics stage I endometrioid endometrial cancer. Int J Gynecol Cancer. 2013;23(4):690–7.
- 65. Schink JC, Rademaker AW, Miller DS, Lurain JR. Tumor size in endometrial cancer. Cancer. 1991;67(11):2791–4.
- Leach MO, Morgan B, Tofts PS, Buckley DL, Huang W, Horsfield MA, et al. Imaging vascular function for early stage clinical trials

using dynamic contrast-enhanced magnetic resonance imaging. Eur Radiol. 2012;22(7):1451–64.

- Vaupel P, Mayer A. Hypoxia in cancer: significance and impact on clinical outcome. Cancer Metastasis Rev. 2007;26(2):225–39.
- Carmeliet P, Jain RK. Molecular mechanisms and clinical applications of angiogenesis. Nature. 2011;473(7347):298–307.
- Nakamura K, Kodama J, Okumura Y, Hongo A, Kanazawa S, Hiramatsu Y. The SUVmax of 18F-FDG PET correlates with histological grade in endometrial cancer. Int J Gynecol Cancer. 2010;20(1):110–5.
- Haldorsen IS, Popa M, Fonnes T, Brekke N, Kopperud R, Visser NC, et al. Multimodal imaging of orthotopic mouse model of endometrial carcinoma. PLoS One. 2015;10(8), e0135220.
- Harry VN, Semple SI, Parkin DE, Gilbert FJ. Use of new imaging techniques to predict tumour response to therapy. Lancet Oncol. 2010;11(1):92–102.
- Celik O, Hascalik S, Sarac K, Meydanli MM, Alkan A, Mizrak B. Magnetic resonance spectroscopy of premalignant and malignant endometrial disorders: a feasibility of in vivo study. Eur J Obstet Gynecol Reprod Biol. 2005;118(2):241–5.
- Okada T, Harada M, Matsuzaki K, Nishitani H, Aono T. Evaluation of female intrapelvic tumors by clinical proton MR spectroscopy. J Magn Reson Imaging. 2001;13(6):912–7.
- Zhang J, Cai S, Li C, Sun X, Han X, Yang C, et al. Can magnetic resonance spectroscopy differentiate endometrial cancer? Eur Radiol. 2014;24(10):2552–60.

- Han X, Kang J, Zhang J, Xiu J, Huang Z, Yang C, et al. Can the signal-to-noise ratio of choline in magnetic resonance spectroscopy reflect the aggressiveness of endometrial cancer? Acad Radiol. 2015;22(4):453–9.
- 76. Trousil S, Lee P, Pinato DJ, Ellis JK, Dina R, Aboagye EO, et al. Alterations of choline phospholipid metabolism in endometrial cancer are caused by choline kinase alpha overexpression and a hyperactivated deacylation pathway. Cancer Res. 2014;74(23): 6867–77.
- 77. Ganeshan B, Miles KA. Quantifying tumour heterogeneity with CT. Cancer Imaging. 2013;13140–49.
- Lai CH, Lin G, Yen TC, Liu FY. Molecular imaging in the management of gynecologic malignancies. Gynecol Oncol. 2014;135(1):156–62.
- 79. Eriksson LS, Lindqvist PG, Floter RA, Dueholm M, Fischerova D, Franchi D, et al. Transvaginal ultrasound assessment of myometrial and cervical stromal invasion in women with endometrial cancer: interobserver reproducibility among ultrasound experts and gynecologists. Ultrasound Obstet Gynecol. 2015;45(4):476–82.
- Hori M, Kim T, Murakami T, Imaoka I, Onishi H, Nakamoto A, et al. MR imaging of endometrial carcinoma for preoperative staging at 3.0 T: comparison with imaging at 1.5 T. J Magn Reson Imaging. 2009;30(3):621–30.
- Rechichi G, Galimberti S, Signorelli M, Perego P, Valsecchi MG, Sironi S. Myometrial invasion in endometrial cancer: diagnostic performance of diffusion-weighted MR imaging at 1.5-T. Eur Radiol. 2010;20(3):754–62.