



# The Course of Carotid Plaque Vulnerability Assessed by Advanced Neurosonology

Sander Johan Aarli<sup>1,2\*</sup>, Lars Thomassen<sup>1,2</sup>, Ulrike Waje-Andreassen<sup>1,3</sup>, Nicola Logallo<sup>4</sup>, Christopher Elnan Kvistad<sup>1,2</sup>, Halvor Næss<sup>1,5</sup> and Annette Fromm<sup>1</sup>

<sup>1</sup> Department of Neurology, Haukeland University Hospital, Bergen, Norway, <sup>2</sup> Department of Clinical Medicine, University of Bergen, Bergen, Norway, <sup>3</sup> Department of Biological and Medical Psychology, University of Bergen, Bergen, Norway, <sup>4</sup> Department of Neurosurgery, Haukeland University Hospital, Bergen, Norway, <sup>5</sup> SESAM – Centre for Age-Related Medicine, Stavanger University Hospital, Stavanger, Norway

### **OPEN ACCESS**

### Edited by:

Anna Bersano, Fondazione IRCCS Istituto Neurologio Carlo Besta, Italy

### Reviewed by:

Marialuisa Zedde, Local Health Authority of Reggio Emilia, Italy Massimo Del Sette, Ente Ospedaliero Ospedali Galliera. Italy

### \*Correspondence:

Sander Johan Aarli sander.johan.aarli@helse-bergen.no

### Specialty section:

This article was submitted to Stroke, a section of the journal Frontiers in Neurology

Received: 29 April 2021 Accepted: 28 July 2021 Published: 20 August 2021

### Citation:

Aarli SJ, Thomassen L, Waje-Andreassen U, Logallo N, Kvistad CE, Næss H and Fromm A (2021) The Course of Carotid Plaque Vulnerability Assessed by Advanced Neurosonology. Front. Neurol. 12:702657. doi: 10.3389/fneur.2021.702657 **Background:** Carotid artery atherosclerosis is a major risk factor for ischemic stroke. This risk is related to plaque vulnerability and is characterized by plaque morphology, intraplaque neovascularization, and cerebral microembolization. Advanced neurosonology can identify vulnerable plaques and aid in preventing subsequent stroke. We aimed to assess the time course of cerebral microembolization and intraplaque neovascularization during 6 months of follow-up and to explore the utility of advanced neurosonology in patients with acute cerebral ischemia.

**Methods:** Fifteen patients with acute cerebral ischemia and carotid artery plaques underwent comprehensive extra- and intracranial ultrasound examinations, including microemboli detection and contrast-enhanced ultrasound. The examinations were repeated after 3 and 6 months.

**Results:** We examined 28 plaques in 15 patients. The ultrasonographic features of plaque vulnerability were frequent in symptomatic and asymptomatic plaques. There were no significant differences in stenosis degree, plaque composition, plaque surface, neovascularization, or cerebral microembolization between symptomatic and asymptomatic plaques, but symptomatic plaques had a higher number of vulnerable features. None of the patients had recurrent clinical stroke or transient ischemic attack during the follow-up period. We observed a decrease in cerebral microembolization at 6 months, but no significant change in intraplaque neovascularization.

**Conclusions:** In patients with acute cerebral ischemia and carotid artery plaques, cerebral microembolization decreased during 6 months of follow-up, indicating plaque stabilization.

Clinical Trial Registration: Clinical Trial.gov, identifier NCT02759653.

1

Keywords: atherosclerosis, carotid artery disease, contrast-enhanced ultrasound, microembolic signals, neovascularization, plaque vulnerability, Sonazoid

# INTRODUCTION

Carotid artery atherosclerosis is a frequent cause of ischemic stroke (1). Risk stratification and treatment recommendations have traditionally been based on the degree of stenosis and the occurrence of ischemic events in the corresponding vascular territory (2, 3). However, there is evidence that other plaque features also influence the risk of stroke (4-6). This evidence has led to the concept of the vulnerable plaque, characterized by plaque echolucency, lipid-rich necrotic core, thin fibrous cap, infiltration of inflammatory cells, intraplaque neovascularization, intraplaque hemorrhage, surface ulceration, and cerebral microembolization (7-9). Intraplaque neovascularization (IPN) seems to be a useful indicator of plaque vulnerability, and previous studies have shown a strong correlation between the degree of IPN and the risk of plaque rupture and subsequent stroke (10, 11). IPN can be detected and measured in vivo by contrast-enhanced ultrasound (CEUS), which corresponds well with histopathological findings (12-14). The presence of microembolic signals (MES) on transcranial Doppler indicates ongoing embolization and is an independent predictor of future stroke in symptomatic and asymptomatic carotid artery disease (15, 16). Data on the time course of MES and IPN in patients with carotid plaques are limited (17-19). We aimed to assess temporal changes in microembolization and neovascularization during a 6-month follow-up study and explored the utility of advanced neurosonology in acute ischemic stroke.

### MATERIALS AND METHODS

# **Study Protocol**

The study was conducted at the Department of Neurology at Haukeland University Hospital in Bergen, Norway. The Regional Committee for Medical and Health Research Ethics of Western Norway (REC West 2015/1217) approved the study, and written informed consent was obtained from all participants. We included 15 non-consecutive patients admitted between August 2016 and November 2017 with acute cerebral ischemia and carotid artery atherosclerosis detected on routine duplex ultrasound. Both symptomatic and asymptomatic carotid plaques were included. A carotid artery plaque was defined as symptomatic if it was related to a recent clinical event such as an acute cerebral infarction or a transient ischemic attack (TIA). All patients underwent cerebral computed tomography (CT) and computed tomography angiography (CTA) of the preand intracerebral vessels on admission and cerebral magnetic resonance imaging (MRI) on the same or next day. We used a standardized questionnaire from The Norwegian Stroke in the Young Study (NOR-SYS) adapted to our study that comprised medical history, vascular risk factors, and current medication (20). An experienced vascular neurologist (AF) performed all extra- and intracranial ultrasound examinations using a Philips iU22 ultrasound machine with a 9-3 MHz linear array transducer and a 5-1 MHz sector array probe (Philips Medical Systems, Bothell, WA, USA) and a Nicolet<sup>®</sup> SONARA<sup>®</sup> Transcranial Doppler System (Natus Neurology Incorporated,

Middleton, WI, USA). The non-contrast examinations were performed as described in the NOR-SYS protocol (20). We used the maximum percentage area reduction in the crosssectional plane for stenosis grading, and the results were stratified as <50, 50-69,  $\ge 70\%$  but less than near occlusion, near occlusion, or total occlusion. Because diameter reduction is an inaccurate parameter in irregular luminal narrowing (21), we chose to use area reduction, as this is a more accurate parameter for the hemodynamic effect of any plaque. Plaque surface was classified as regular, irregular, or ulcerating, and plaque composition was classified as hyperechoic, iso-/hypoechoic, or mixed. IPN was investigated with CEUS using an intravenous bolus injection of 0.3 mL stabilized perfluorobutane (PFB) microbubbles (Sonazoid<sup>TM</sup>, GE Healthcare, Oslo, Norway) as the contrast agent (18, 22). We used a low mechanical index (0.06) to prevent disruption of microbubbles. IPN was graded semi-quantitatively according to previous studies as none, limited (limited appearance of contrast agent bubbles within the plaque), moderate (constant appearance of contrast agent bubbles within the plaque), or extensive (pulsating vessel within the plaque) (23). Microemboli detection was performed before CEUS to avoid misinterpreting PFB microbubbles as stroke-related microemboli. Both middle cerebral arteries were insonated through the temporal bone window with 2 MHz pulsed-wave transducers for 60 min. Power and gain were kept as low as possible to reduce background noise. High-intensity transient signals were automatically detected by the software and independently categorized by two experienced observers (AF and SJA) as either MES or artifacts. We used the MES criteria defined by the Consensus Committee of the Ninth International Cerebral Hemodynamic Symposium (24). In case of discrepancy between the investigators, a consensus was reached through a second joint review. The evaluation of MES was blinded to other plaque characteristics. When assessing the number of vulnerable neurosonological features for each plaque, the degree of stenosis was dichotomized into <70 or ≥70%; plaque surface, into regular or irregular/ulcerating; plaque composition, into hyperechoic or isoechoic/hypoechoic/mixed; and IPN, into non/limited or moderate/extensive. Electrocardiogram and 24-h Holter monitoring were performed to identify possible competing sources of microembolization. Treatment decisions were made according to department routines and clinical guidelines. Medical treatment involved single- or dual antiplatelet therapy combined with high-dose statin therapy and adequate treatment of vascular risk factors. Carotid endarterectomy was considered for patients with symptomatic carotid stenosis >70% irrespective of features of plaque vulnerability, and for patients with symptomatic 50-69% stenosis with features of plaque vulnerability. After 3 and 6 months, outpatient follow-up examinations were performed, including questionnaires regarding recurrent ischemic events, vascular risk factors and adherence to medical treatment, carotid duplex sonography, microemboli detection, and CEUS. The primary outcome measure was recurrent ischemic stroke or TIA. Secondary outcome measures were other acute cardiovascular events (coronary artery disease or peripheral artery disease).

# **Statistical Analysis**

STATA 16.1 (StataCorp, College Station, TX, USA) was used for statistical analyses. Continuous variables are presented as median (interquartile range) and categorical variables as numbers (percentages). Univariate logistic regression analyses were performed to evaluate whether ultrasonographic features of plaque vulnerability could predict symptomatic plaques at baseline and explore potential associations between the different plaque features. For these analyses, the vulnerable plaque features were dichotomized as previously described. Linear regression was applied to determine whether the number of vulnerable plaque features differed between symptomatic and asymptomatic plaques. We used clustering to adjust for dependency between different plaques in the same patient. To investigate changes in IPN and MES occurrence during follow-up, we fitted a multilevel mixed-effects logistic regression model and adjusted for dependency between repeated measurements in the same plaque and between different plaques in the same patient. In this model, the degree of IPN was dichotomized to none/limited or moderate/extensive in accordance with previous studies (25, 26). Operated plaques were not included in the longitudinal analyses. For all analyses, p < 0.05 was considered to indicate statistical significance. Due to the descriptive study design, power calculations were not performed.

# **RESULTS**

# **Patient Demographics**

Fifteen patients (age range: 44-70 years) were included. Of these, 13 had bilateral carotid plaques; therefore, 28 plaques were examined in total. Patient characteristics at baseline are presented in Table 1, and ultrasonographic plaque characteristics at baseline are shown in Table 2. The included patients had a considerable burden of vascular risk factors such as hypertension (53.5%), dyslipidemia (46.7%), and current smoking (60%). Further, 60% had a family history of cardiovascular disease, and 66.7% had increased waist-hip ratio and body mass index  $\geq$ 25 kg/m<sup>2</sup>. The median number of vascular risk factors was 3 (interquartile range: 2-5). Eleven patients had MRI-verified acute cerebral infarctions with corresponding carotid artery plaques. Among the remaining four patients, two had clinical TIA from the anterior circulation with corresponding carotid plaques, one had a branch retinal artery occlusion with corresponding carotid plaque, and one had cerebral infarctions in the posterior circulation only without a fetal origin of the posterior cerebral arteries. None of the acute cerebral infarctions had a lacunar appearance on MRI. Atrial fibrillation or other competing sources of emboli were not detected in any of the patients. Thus, acute cerebral infarctions were considered to be related to the corresponding carotid plaques.

# Features of Plaque Vulnerability at Baseline

Features associated with plaque vulnerability were frequently found in our study. Twenty-two (78.6%) plaques had iso-/hypoechoic or mixed composition, and 19 (67.9%) had an irregular or ulcerated surface. IPN was found in 19 (67.9%) plaques, and 10 (35.7%) of the plaques had MES in the

TABLE 1 | Patient characteristics at baseline.

	<i>N</i> = 15
Age (years)	59.5 ± 8.1
Male sex	11 (73.3)
Previous stroke/TIA	4 (26.7)
Coronary artery disease	2 (13.3)
Peripheral artery disease	1 (6.7)
Hypertension	8 (53.3)
Dyslipidemia	7 (46.7)
Diabetes mellitus	1 (6.7)
Smoking	
Current	9 (60.0)
Former	5 (33.3)
Family history of CVD	9 (60.0)
Overweight/obesity	10 (66.7)
Increased waist-hip ratio	10 (66.7)
Bilateral plaques	13 (86.7)
Bilateral symptomatic plaques	1 (6.7)

TIA. transient ischemic attack: CVD, cardiovascular disease.

corresponding vascular territory. The interrater reliability for MES evaluation was substantial, with a kappa score (AF and SJA) of 0.8. Degree of stenosis, plaque composition, plaque surface, degree of IPN, and presence of MES were not significantly different between symptomatic and asymptomatic plaques, but symptomatic plaques had a higher number of vulnerable features (correlation coefficient: 0.93, 95% CI: 0.03–1.83, p=0.04). We found no significant association between the degree of IPN and the occurrence of corresponding MES. The only total occlusion was an acute thrombotic occlusion at the site of a highly neovascularized atherosclerotic plaque with severe luminal narrowing. Repeated CEUS examinations revealed a minimal recanalization that remained non-visualized on CTA.

# Follow-Up

None of the patients reported recurrent clinical stroke or TIA during the follow-up. Further, there were no other acute cardiovascular events in the same period. One patient died of an unknown cause before the 6-months follow-up visit, while the remaining 14 completed the follow-up period according to the study protocol. Six patients underwent unilateral carotid endarterectomy of a symptomatic carotid artery plaque, while the remaining patients received medical treatment. Changes in the degree of IPN and MES occurrence during follow-up are presented in **Table 3** and **Figure 1**. At 3 months, there were no significant changes in the degree of IPN or the occurrence of MES. At 6 months, we found a significant decrease in MES occurrence (OR: 0.15, 95% CI: 0.02–0.90, p=0.04), but the degree of IPN was not significantly different. Surgically removed plaques were excluded from the follow-up analyses.

TABLE 2 | Plaque characteristics at baseline.

	Symptomatic N = 15	Asymptomatic N = 13	Total <i>N</i> = 28
Stenosis degree			
<50%	7 (46.7)	8 (61.5)	15 (53.6)
50-69%	3 (20.0)	3 (23.1)	6 (21.4)
≥70%	2 (13.3)	2 (15.4)	4 (14.3)
Near occlusion	2 (13.3)	0 (0.0)	2 (7.1)
Total occlusion	1 (6.7)	0 (0.0)	1 (3.6)
Plaque surface			
Regular	2 (13.3)	6 (46.2)	8 (28.6)
Irregular	6 (40.0)	2 (15.4)	8 (28.6)
Ulcerating	6 (40.0)	5 (38.5)	11 (39.3)
N/A	1 (6.7)*	0 (0.0)	1 (3.6)
Plaque composition			
Hyperechoic	2 (13.3)	4 (30.8)	6 (21.4)
Iso-/hypoechoic	4 (26.7)	1 (7.7)	5 (17.9)
Mixed	9 (60.0)	8 (61.5)	17 (60.7)
Neovascularization			
None	2 (13.3)	7 (53.8)	9 (32.1)
Limited	4 (26.7)	3 (23.1)	7 (25.0)
Moderate	6 (40.0)	1 (7.7)	7 (25.0)
Extensive	3 (20.0)	2 (15.4)	5 (17.9)
Microembolization			
MES negative	9 (60.0)	6 (46.2)	15 (53.6)
MES positive	5 (33.3)	5 (38.5)	10 (35.7)
Artifacts/not performed	1 (6.7)	2 (15.4)	3 (10.7)
Number of vulnerable p	aque features		
0	0 (0.0)	2 (15.4)	2 (7.1)
1	0 (0.0)	2 (15.4)	2 (7.1)
2	4 (26.7)	4 (30.8)	8 (28.6)
3	8 (53.3)	4 (30.8)	12 (42.9)
4	3 (20.0)	1 (7.7)	4 (14.3)
5	0 (0.0)	0 (0.0)	0 (0.0)

<sup>\*</sup>Total occlusion.

### DISCUSSION

Ultrasonographic features of plaque vulnerability were frequent in both symptomatic and asymptomatic carotid artery plaques. The frequencies of plaque echolucency, IPN, and MES occurrence were in the same range as reported in other studies (25, 27, 28). However, comparison between studies was difficult due to methodological differences, heterogeneity in clinical cohorts, and small sample sizes.

We found a significant association between an increasing number of vulnerable plaque features and symptomatic plaques. This finding is expected, as the individual features included are known to predict symptomatic disease (4, 6, 16). In our study, the individual plaque features did not differ significantly between symptomatic and asymptomatic plaques. This may be because of the small sample size, but it may also be related to the fact that the symptomatic and asymptomatic plaques were investigated in the same patients. Atherosclerosis is a systemic disease, and

TABLE 3 | Neovascularization and microembolization during follow-up.

	Baseline N = 28	3 months <i>N</i> = 28	6 months <i>N</i> = 26
Neovascularization			
None/Limited	16 (57.1)	14 (50.0)	16 (61.5)
None	9 (32.1)	7 (25.0)	9 (34.6)
Limited	7 (25.0)	7 (25.0)	7 (26.9)
Moderate/extensive	12 (42.9)	4 (14.3)	3 (11.5)
Moderate	7 (25.0)	2 (7.1)	2 (7.7)
Extensive	5 (17.9)	2 (7.1)	1 (3.8)
Not performed	0 (0.0)	10 (35.7)	7 (26.9)
Microembolization			
MES negative	15 (53.6)	14 (50.0)	18 (69.2)
MES positive	10 (35.7)	6 (21.4)	2 (7.7)
Artifacts/not performed	3 (10.7)	8 (28.6)	6 (23.1)

MES, microembolic signals.

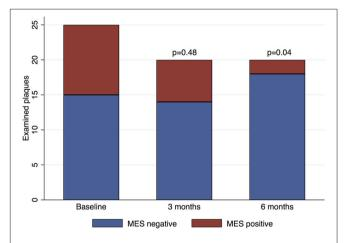

**FIGURE 1** | Microemboli occurrence during follow-up. Baseline: 25 examined plaques in 14 patients. Three-month follow-up: 20 plaques in 14 patients. Six-month follow-up: 20 plaques in 13 patients. The surgically removed plaques were excluded from the longitudinal analyses. MES, microembolic signals.

ultrasound features associated with plaque vulnerability were also frequent in asymptomatic plaques. Thus, it may have been a certain degree of coincidence related to whether the patient's right or left carotid plaque became symptomatic first, leading to hospital admission. This concern could have been addressed by including a control group with asymptomatic plaques only, but this was not done in our study.

We did not find an association between increased IPN and MES occurrence, likely because MES detection was done 3–5 days after admission and after the initiation of platelet inhibition. While changes to the degree of IPN are gradual, MES are most frequent in the early phase of acute stroke, and MES occurrence is, to a greater extent than IPN, affected by antithrombotic treatment (29, 30). Other studies have shown an association between IPN and MES occurrence (28, 31). Zhou et al. carried out MES detection within 3 days, while the time frame was not

MES, microembolic signals.

specified in the paper by Ritter et al. Both studies used sulfur hexafluoride (SonoVue<sup>®</sup>) as the contrast agent. We chose to use PFB microbubbles because PFB showed better contrast properties with higher signal intensity and more extended durability than sulfur hexafluoride, in our experience.

We observed a significant decrease in MES occurrence at 6 months. To our knowledge, no other study has examined the course of MES in the months after a stroke or TIA, but one study found a similar decrease in MES occurrence at 1 year compared to the baseline examination (17). This decrease is plausible and probably attributed to antithrombotic and statin treatment and the elapsed time since the ischemic event, indicating disease stabilization. The decreased MES occurrence in our study also corresponds to the absence of recurrent clinical stroke or TIA during follow-up.

Histopathological studies have found an inverse correlation between the elapsed time after an ischemic event and the degree of IPN, implying a decrease in IPN during plaque remodeling (18, 32). During the 6 months of follow-up, we found no significant changes in IPN. A Japanese CEUS study found a non-significant trend toward reduced IPN in plaques that had been asymptomatic for >6 months (18), while another study demonstrated reduced IPN after 2 years of atorvastatin therapy (19). It is possible that 6 months of follow-up is insufficient to detect a decrease in IPN, as these changes are gradual. The semiquantitative grading of IPN used in our study may be less precise than a quantitative approach. Commercially available software enables quantitative determination of IPN, but the current software programs have limitations with respect to movement artifacts, calcified plaques, and pseudo-enhancement in the far wall due to non-linear propagation of ultrasound waves (14, 33). Most of the plaques in our study were located in the far wall of the carotid vessel, and we considered a semi-quantitative grading to be satisfactory. A comparative study shows a good correlation between semi-quantitative grading and quantitative measurements (34).

Due to the absence of recurrent ischemic events, it is not possible to determine the prognostic value of neurosonological surrogate markers of plaque vulnerability. However, our longitudinal data support the use of advanced neurosonology to observe plaque stabilization over time and to identify plaques that remain vulnerable and may need intensified medical treatment or surgical intervention. To our knowledge, this is the first study to assess the course of both cerebral microembolization and intraplaque neovascularization in the months following an ischemic event attributed to carotid artery disease. The main strengths of our study are the comprehensive cerebrovascular evaluation and the stringent follow-up with repeated standardized measurements. Our MES records were independently assessed by two experienced observers to increase data reproducibility, and the interrater reliability was substantial. However, the study also has some limitations. The sample size is small, reducing the possibility of subgroup analyses. Due to the small sample size and non-consecutive patient enrolment, the prevalence of vulnerable plaque features in our study may not be generalizable to all patients with carotid artery disease. Still, we believe that the temporal changes described in our study are generalizable to the target population. With respect to MES detection, it is possible that some cerebral microemboli may have originated from other sources such as atrial fibrillation, valvular heart disease, or aortic arch atherosclerosis. None of the patients had documented atrial fibrillation on Holter monitoring, but echocardiography and aortic imaging were not performed in all patients. Another limitation is the fact that MRI was not repeated during the follow-up period; hence, clinically silent recurrent infarctions may have been missed.

This study adds to the current knowledge of the course of carotid plaque vulnerability in ischemic stroke. Our future aim is to include ultrasonographic features of plaque vulnerability in vascular risk evaluations to identify patients with high risk and a need for stringent follow-up.

# CONCLUSIONS

In patients with acute cerebral ischemia and carotid plaques, we observed a decrease in cerebral microembolization during 6 months of follow-up, indicating plaque stabilization over time. There were no significant changes in IPN during this period.

# **DATA AVAILABILITY STATEMENT**

The raw data supporting the conclusions of this article will be made available by the authors, without undue reservation.

### ETHICS STATEMENT

The studies involving human participants were reviewed and approved by The Regional Committee for Medical and Health Research Ethics of Western Norway (REC West). The patients/participants provided their written informed consent to participate in this study.

# **AUTHOR CONTRIBUTIONS**

AF and LT conceived and designed the study. AF, LT, UW-A, and HN contributed to the collection of data. SA and AF analyzed the data and drafted the manuscript. All authors contributed to the interpretation of the results, critically revised the manuscript, and approved the submitted version for publication.

### **FUNDING**

This work was funded by the Western Norway Regional Health Authority (grant numbers: 911906, 912216).

### **ACKNOWLEDGMENTS**

We gratefully acknowledge Professor Øystein A. Haaland at the Department of Global Public Health and Primary Care, University of Bergen, for statistical consultation. This manuscript was edited for English Language by Charlesworth Author Services.

# **REFERENCES**

- Kolominsky-Rabas PL, Weber M, Gefeller O, Neundoerfer B, Heuschmann PU. Epidemiology of ischemic stroke subtypes according to TOAST criteria: incidence, recurrence, and long-term survival in ischemic stroke subtypes: a population-based study. Stroke. (2001) 32:2735–40. doi: 10.1161/hs1201.100209
- Orrapin S, Rerkasem K. Carotid endarterectomy for symptomatic carotid stenosis. Cochr Database Syst Rev. (2017) 6:Cd001081. doi: 10.1002/14651858.CD001081.pub3
- Naylor AR, Ricco JB, de Borst GJ, Debus S, de Haro J, Halliday A, et al. Editor's choice - management of atherosclerotic carotid and vertebral artery disease: 2017 clinical practice guidelines of the European Society for Vascular Surgery (ESVS). Eur J Vasc Endovasc Surg. (2018) 55:3– 81. doi: 10.1016/j.ejvs.2017.06.021
- 4. Nicolaides AN, Kakkos SK, Kyriacou E, Griffin M, Sabetai M, Thomas DJ, et al. Asymptomatic internal carotid artery stenosis and cerebrovascular risk stratification. *J Vasc Surg.* (2010) 52:1486–96.e1-5. doi: 10.1016/j.jvs.2010.07.021
- Prati P, Tosetto A, Casaroli M, Bignamini A, Canciani L, Bornstein N, et al. Carotid plaque morphology improves stroke risk prediction: usefulness of a new ultrasonographic score. *Cerebrovasc Dis.* (2011) 31:300– 4. doi: 10.1159/000320852
- Ibrahimi P, Jashari F, Nicoll R, Bajraktari G, Wester P, Henein MY. Coronary and carotid atherosclerosis: how useful is the imaging? *Atherosclerosis*. (2013) 231:323–33. doi: 10.1016/j.atherosclerosis.2013. 09.035
- Naghavi M, Libby P, Falk E, Casscells SW, Litovsky S, Rumberger J, et al. From vulnerable plaque to vulnerable patient: a call for new definitions and risk assessment strategies: Part I. Circulation. (2003) 108:1664–72. doi: 10.1161/01.CIR.0000087480.94 275.97
- Nighoghossian N, Derex L, Douek P. The vulnerable carotid artery plaque: current imaging methods and new perspectives. Stroke. (2005) 36:2764–72. doi: 10.1161/01.STR.0000190895.519 34.43
- 9. Langheinrich AC, Τ, Bohle Kampschulte M, Buch RM. Vasa and atherosclerosis Quid vasorum novi? (2007)10.1160/TH06-12-Thromb Haemost. 97.873-9 doi:
- McCarthy MJ, Loftus IM, Thompson MM, Jones L, London NJ, Bell PR, et al. Angiogenesis and the atherosclerotic carotid plaque: an association between symptomatology and plaque morphology. *J Vasc Surg.* (1999) 30:261– 8. doi: 10.1016/S0741-5214(99)70136-9
- Moreno PR, Purushothaman KR, Fuster V, Echeverri D, Truszczynska H, Sharma SK, et al. Plaque neovascularization is increased in ruptured atherosclerotic lesions of human aorta: implications for plaque vulnerability. Circulation. (2004) 110:2032–8. doi: 10.1161/01.CIR.0000143233.878 54.23
- Ten Kate GL, van den Oord SC, Sijbrands EJ, van der Lugt A, de Jong N, Bosch JG, et al. Current status and future developments of contrast-enhanced ultrasound of carotid atherosclerosis. J Vasc Surg. (2013) 57:539–46. doi: 10.1016/j.jvs.2012. 07.028
- Varetto G, Gibello L, Castagno C, Quaglino S, Ripepi M, Benintende E, et al. Use of contrast-enhanced ultrasound in carotid atherosclerotic disease: limits and perspectives. *BioMed Res Int.* (2015) 2015;293163. doi: 10.1155/2015/ 293163
- Schinkel AFL, Bosch JG, Staub D, Adam D, Feinstein SB. Contrastenhanced ultrasound to assess carotid intraplaque neovascularization. *Ultrasound Med Biol.* (2020) 46:466–78. doi: 10.1016/j.ultrasmedbio.2019. 10.020
- Markus HS, MacKinnon A. Asymptomatic embolization detected by Doppler ultrasound predicts stroke risk in symptomatic carotid artery stenosis. Stroke. (2005) 36:971–5. doi: 10.1161/01.STR.0000162717.62 684.40

- Markus HS, King A, Shipley M, Topakian R, Cullinane M, Reihill S, et al. Asymptomatic embolisation for prediction of stroke in the Asymptomatic Carotid Emboli Study (ACES): a prospective observational study. *Lancet Neurol*. (2010) 9:663–71. doi: 10.1016/S1474-4422(10)70 120-4
- Spence JD, Tamayo A, Lownie SP, Ng WP, Ferguson GG. Absence of microemboli on transcranial Doppler identifies low-risk patients with asymptomatic carotid stenosis. Stroke. (2005) 36:2373–8. doi: 10.1161/01.STR.0000185922.49809.46
- Saito K, Nagatsuka K, Ishibashi-Ueda H, Watanabe A, Kannki H, Iihara K. Contrast-enhanced ultrasound for the evaluation of neovascularization in atherosclerotic carotid artery plaques. Stroke. (2014) 45:3073–5. doi: 10.1161/STROKEAHA.114.006483
- Xu B, Xing J, Wu W, Zhang WJ, Zhu QQ, Zhang D, et al. Improved plaque neovascularization following 2-year atorvastatin therapy based on contrastenhanced ultrasonography: a pilot study. Exp Ther Med. (2018) 15:4491– 7. doi: 10.3892/etm.2018.5926
- Fromm A, Thomassen L, Naess H, Meijer R, Eide GE, Krakenes J, et al. The Norwegian Stroke in the Young Study (NOR-SYS): rationale and design. BMC Neurol. (2013) 13:89. doi: 10.1186/1471-2377-13-89
- von Reutern GM, Goertler MW, Bornstein NM, Del Sette M, Evans DH, Hetzel A, et al. Grading carotid stenosis using ultrasonic methods. Stroke. (2012) 43:916–21. doi: 10.1161/STROKEAHA.111.636084
- Sontum PC. Physicochemical characteristics of Sonazoid, a new contrast agent for ultrasound imaging. *Ultrasound Med Biol.* (2008) 34:824–33. doi: 10.1016/j.ultrasmedbio.2007. 11.006
- Shah F, Balan P, Weinberg M, Reddy V, Neems R, Feinstein M, et al. Contrast-enhanced ultrasound imaging of atherosclerotic carotid plaque neovascularization: a new surrogate marker of atherosclerosis? Vasc Med. (2007) 12:291–7. doi: 10.1177/1358863X070 83363
- Basic identification criteria of Doppler microembolic signals. Consensus Committee of the Ninth International Cerebral Hemodynamic Symposium. Stroke. (1995) 26:1123. doi: 10.1161/01.STR.26.6.1123
- Coli S, Magnoni M, Sangiorgi G, Marrocco-Trischitta MM, Melisurgo G, Mauriello A, et al. Contrast-enhanced ultrasound imaging of intraplaque neovascularization in carotid arteries: correlation with histology and plaque echogenicity. J Am Coll Cardiol. (2008) 52:223–30. doi: 10.1016/j.jacc.2008. 02.082
- Zhu Y, Deng YB, Liu YN, Bi XJ, Sun J, Tang QY, et al. Use of carotid plaque neovascularization at contrast-enhanced US to predict coronary events in patients with coronary artery disease. *Radiology*. (2013) 268:54– 60. doi: 10.1148/radiol.13122112
- Singh AS, Atam V, Jain N, Yathish BE, Patil MR, Das L. Association of carotid plaque echogenicity with recurrence of ischemic stroke. North Am J Med Sci. (2013) 5:371–6. doi: 10.4103/1947-2714.114170
- Ritter MA, Theismann K, Schmiedel M, Ringelstein EB, Dittrich R. Vascularization of carotid plaque in recently symptomatic patients is associated with the occurrence of transcranial microembolic signals. Eur J Neurol. (2013) 20:1218–21. doi: 10.1111/ene.12030
- Sliwka U, Lingnau A, Stohlmann WD, Schmidt P, Mull M, Diehl RR, et al. Prevalence and time course of microembolic signals in patients with acute stroke. A prospective study. Stroke. (1997) 28:358–63. doi: 10.1161/01.STR.28.2.358
- Goertler M, Baeumer M, Kross R, Blaser T, Lutze G, Jost S, et al. Rapid decline of cerebral microemboli of arterial origin after intravenous acetylsalicylic acid. Stroke. (1999) 30:66–9. doi: 10.1161/01.STR.30.1.66
- Zhou Y, Xing Y, Li Y, Bai Y, Chen Y, Sun X, et al. An assessment of the vulnerability of carotid plaques: a comparative study between intraplaque neovascularization and plaque echogenicity. *BMC Med Imaging*. (2013) 13:13. doi: 10.1186/1471-2342-13-13
- Mofidi R, Powell TI, Crotty T, Mehigan D, Macerlaine D, Keaveny TV. Angiogenesis in carotid atherosclerotic lesions is associated with timing of ischemic neurological events and presence of computed tomographic cerebral

- infarction in the ipsilateral cerebral hemisphere. *Ann Vasc Surg.* (2008) 22:266–72. doi: 10.1016/j.avsg.2007.11.003
- Thapar A, Shalhoub J, Averkiou M, Mannaris C, Davies AH, Leen EL. Dosedependent artifact in the far wall of the carotid artery at dynamic contrastenhanced US. *Radiology*. (2012) 262:672–9. doi: 10.1148/radiol.11110968
- Akkus Z, Hoogi A, Renaud G, van den Oord SC, Ten Kate GL, Schinkel AF, et al. New quantification methods for carotid intra-plaque neovascularization using contrast-enhanced ultrasound. *Ultrasound Med Biol.* (2014) 40:25– 36. doi: 10.1016/j.ultrasmedbio.2013.09.010

**Conflict of Interest:** The authors declare that the research was conducted in the absence of any commercial or financial relationships that could be construed as a potential conflict of interest.

**Publisher's Note:** All claims expressed in this article are solely those of the authors and do not necessarily represent those of their affiliated organizations, or those of the publisher, the editors and the reviewers. Any product that may be evaluated in this article, or claim that may be made by its manufacturer, is not guaranteed or endorsed by the publisher.

Copyright © 2021 Aarli, Thomassen, Waje-Andreassen, Logallo, Kvistad, Næss and Fromm. This is an open-access article distributed under the terms of the Creative Commons Attribution License (CC BY). The use, distribution or reproduction in other forums is permitted, provided the original author(s) and the copyright owner(s) are credited and that the original publication in this journal is cited, in accordance with accepted academic practice. No use, distribution or reproduction is permitted which does not comply with these terms.