Brain Stimulation 15 (2022) 1065-1072



Contents lists available at ScienceDirect

Brain Stimulation

journal homepage: http://www.journals.elsevier.com/brain-stimulation

Multimodal multi-center analysis of electroconvulsive therapy effects in depression: Brainwide gray matter increase without functional changes



霐

BRAIN

L.A. van de Mortel ^{a, b}, W.B. Bruin ^{a, b}, R.M. Thomas ^{a, b}, C. Abbott ^c, M. Argyelan ^d, P. van Eijndhoven ^e, P. Mulders ^{e, f}, K.L. Narr ^g, I. Tendolkar ^e, J.P.A.J. Verdijk ^{h, i}, J.A. van Waarde^h, H. Bartsch^j, L. Oltedal^{j, k}, G.A. van Wingen^{a, b,}

^a Amsterdam University Medical Centre, University of Amsterdam, Department of Psychiatry, Amsterdam, the Netherlands

^b Amsterdam Neuroscience, Amsterdam, the Netherlands

 $^{
m e}$ Donders Institute for Brain. Cognition and Behavior. Department of Psychiatry. Niimegen, the Netherlands

^f Department of Psychiatry, Radboud University Medical Center, Nijmegen, the Netherlands

^g Departments of Neurology, Psychiatry and Biobehavioral Sciences, Geffen School of Medicine, University of California, California, USA

^h Department of Psychiatry, Rijnstate Hospital, Arnhem, the Netherlands

¹ University of Twente, Enschede, the Netherlands

^j Mohn Medical Imaging and Visualization Centre, Department of Radiology, Haukeland University Hospital, Bergen, Norway

^k Department of Clinical Medicine, University of Bergen, Bergen, Norway

ARTICLE INFO

Article history: Received 5 April 2022 Received in revised form 20 July 2022 Accepted 25 July 2022 Available online 6 August 2022

Keywords: Multimodal Neuroimaging Electroconvulsive therapy Striatum Gray matter Depression

ABSTRACT

Background: Electroconvulsive therapy (ECT) is an effective treatment for severe depression and induces gray matter (GM) increases in the brain. Small-scale studies suggest that ECT also leads to changes in brain functioning, but findings are inconsistent. In this study, we investigated the influence of ECT on changes in both brain structure and function and their relation to clinical improvement using multicenter neuroimaging data from the Global ECT-MRI Research Collaboration (GEMRIC).

Methods: We analyzed T1-weighted structural magnetic resonance imaging (MRI) and functional resting-state MRI data of 88 individuals (49 male) with depressive episodes before and within one week after ECT. We performed voxel-based morphometry on the structural data and calculated fractional amplitudes of low-frequency fluctuations, regional homogeneity, degree centrality, functional connectomics, and hippocampus connectivity for the functional data in both unimodal and multimodal analyses. Longitudinal effects in the ECT group were compared to repeated measures of healthy controls (n = 27).

Results: Wide-spread increases in GM volume were found in patients following ECT. In contrast, no changes in any of the functional measures were observed, and there were no significant differences in structural or functional changes between ECT responders and non-responders. Multimodal analysis revealed that volume increases in the striatum, supplementary motor area and fusiform gyrus were associated with local changes in brain function.

Conclusion: These results confirm wide-spread increases in GM volume, but suggest that this is not accompanied by functional changes or associated with clinical response. Instead, focal changes in brain function appear related to individual differences in brain volume increases.

© 2022 The Authors. Published by Elsevier Inc. This is an open access article under the CC BY license (http://creativecommons.org/licenses/by/4.0/).

1. Introduction

E-mail address: g.a.vanwingen@amsterdamumc.nl (G.A. van Wingen).

Electroconvulsive therapy (ECT) is the most effective treatment for acute episodes in major depressive disorder (MDD). ECT

https://doi.org/10.1016/j.brs.2022.07.053

1935-861X/© 2022 The Authors. Published by Elsevier Inc. This is an open access article under the CC BY license (http://creativecommons.org/licenses/by/4.0/).

^c Department of Psychiatry, University of New Mexico, Albuquerque, NM, USA

^d Feinstein Institutes for Medical Research, Institute of Behavior Science, BioMend Division, Manhasset, NY, USA

^{*} Corresponding author.Department of Psychiatry, Amsterdam UMC, location AMC, Meibergdreef 5, 1100 DD, Amsterdam, the Netherlands.

involves the administration of brief electrical pulses to the brain in anesthetized patients in order to induce generalized seizures. However, ECT is also associated with side-effects such as transient memory loss and other cognitive deficits [1,2], and is therefore typically only used for very severe or treatment-resistant patients. Although the treatment protocol for ECT has drastically changed over the decades and possible side effects have been significantly reduced, further research into ECT is warranted to understand the working mechanism, reduce the stigma that is associated with it, and further optimize the treatment.

Despite ECT being one of the oldest treatments for clinical depression [3], little is known about the biological effects of ECT on the brain and the subsequent alleviations of clinical symptoms. Longitudinal neuroimaging studies using magnetic resonance imaging (MRI) on patients undergoing ECT show an increase in hippocampal gray matter volume [4,5], specifically in the dentate gyrus which is known to be involved in neurogenesis. Many theories on the working mechanism of ECT therefore assume a neuro-, synapto- and/or angiogenic process [6-9], which in turn could lead to structural increases in brain volumes in several regions following ECT such as the temporal cortex and anterior cingulate cortex [10]. However, some studies have shown that these structural increases revert to baseline six months after ECT [11], and recent large-scale studies are inconclusive on whether structural change correlates with symptom improvement [12-14]. These large structural increases with different possible causes therefore seem unable to explain the beneficial effects of ECT.

Besides brain structure, multiple studies have shown an effect of ECT on brain function. When measuring brain function with resting-state fMRI, studies generally use local functional parameters such as the fractional amplitude of low-frequency fluctuations (fALFF), which is a measure of the intensity of spontaneous neural activity, and regional homogeneity (ReHo), a measure of the similarity of local neural activity with the surrounding tissue. Additionally, less local parameters such as functional connectivity (FC) and degree centrality (DC) measure the temporal dependencies of brain regions based on their activity, and the connectivity of an individual region with the rest of the brain, respectively.

For example, one study reported increased ALFF values in the anterior cingulate cortex and middle frontal gyrus following ECT, while decreased values in the precentral gyrus and superior frontal gyrus also have been reported [15,16]. Proximal to these regions, ALFF and DC have shown to increase in the dorsomedial/lateral prefrontal cortex, as well as the bilateral orbitofrontal cortex following ECT, all of which are involved in reward and executive networks [17,18]. Furthermore, an increase in FC in the right hippocampus to the left superior temporal lobe correlated with symptom improvement [19], as well as an increase in FC from the anterior cingulate cortex to hippocampal, orbitofrontal cortex, and temporal pole regions [15]. However, most of these findings were typically based on small samples (with N < 30), and/or did not include a control group. The reported changes in brain function may therefore reflect unstable effects due to small sample sizes, or brain changes that are influenced by test-retest effects in healthy controls. An additional limitation of such studies is the focus on one particular brain imaging measure, while the interaction between structural and functional changes may better explain the longer lasting clinical effects of ECT [20]. Although some studies show an overlap between structural and functional brain changes in various psychiatric disorders [21–23], very little is known about how brain function is directly affected following structural changes. Due to the little attention this multimodal relation has received, replication with larger multicenter data is warranted.

In this study, we aimed to gain further insight into the neurobiological processes underlying ECT by investigating the relation between structural and functional alterations in patients with depressive episodes using longitudinal structural and functional MRI scans from four treatment sites in The Global ECT-MRI Research Collaboration (GEMRIC). Data from these patients were compared to longitudinal data from healthy controls.

2. Methods

2.1. Participants

We initially used longitudinal pre- and post ECT neuroimaging data from four GEMRIC sites including 132 patients. After quality control of the MRI data, we excluded 27 patients that did not meet head motion criteria (rotation/translation < 4mm/degrees, average Framewise Displacement (FD)<0.3 mm and/or subjects having more than 4 min of fMRI data with FD < 0.25 mm) and/or imaging quality criteria (limited signal dropout, no artifacts, satisfactory EPI signal-to-noise ratio). We additionally excluded 17 patients with missing clinical variables and/or patients with a current manic episode (see Fig. S1).

The final sample used in this study thus included 88 patients (49 male, median \pm IQR of age: 51.5 \pm 22.75) diagnosed according to ICD-10 with MDD without psychotic symptoms (n = 67), MDD with psychotic symptoms (n = 13) or bipolar affective disorder without psychotic symptoms and a current depressive episode (n = 9). All patients fulfilled the criteria for moderate to severe depression as measured by the Montgomery-Åsberg Depression Rating Scale (MADRS) ranging from 0 to 60 (mean score: 34.5 ± 9) and were tapered off their psychotropic medication prior to their scanning/ ECT sessions. Additionally, we used longitudinal structural and functional data from healthy controls (n = 27, 11 female) available from one GEMRIC site. These were used to compare longitudinal brain changes between controls and patients after the ECT course. All contributing sites received ethics approval from their local ethics committee or institutional review board. In addition, the centralized mega-analysis was approved by the Regional Ethics Committee South-East in Norway (No. 2018/769).

2.2. Electroconvulsive therapy

For details on site-specific ECT procedures, see Ref. [24]. In short, all patients underwent multiple sessions of either right unilateral (RUL, n = 53, number (mean \pm SD) of sessions: 10.5 \pm 2.4), RUL and bitemporal (n = 15, RUL: 6.8 \pm 2.6, bitemporal: 5.3 \pm 3.9), bitemporal (n = 13, 17.6 \pm 6.3), RUL and bifrontal (n = 1, RUL: 6, bifrontal: 3), or bifrontal only (n = 6, 6.8 \pm 3.2) stimulations. All post-ECT scans were conducted within one week after the last ECT session.

2.3. Imaging

Data was acquired on 1 S Avanto 1.5T scanner and three 3T scanners (2 S Allegra 3T and one General Electric HDx 3T). T1-weighted structural MRI scans were acquired with the following parameters: resolution: $1.0/1.3 \times 1.0 \times 1.0/1.2 \text{ mm3}$, TR (ms) = 2530/2530/May 7, 2250, TE = 5.16/1.64/3/3.68, T1 (ms) = 1260/1200/450/850, FOV (mm) = 256*256*176, flip angle (°) = 70/7/8/15.

For the resting-state fMRI data, imaging parameters from the four treatment sites were as follows: TR (ms) = 2000/2000/2000/ 1870, TE (ms) = 30/29/30/35, flip angle (°) = 70/75/*/80,FOV (mm) = 240/240/240/240 number of volumes = 180/154/150/266,voxel size (mm) = [3.4*3.4*5]/[3.75*3.75*4.55]/[3.75*3.75*3]/[3.5*3]. For further details regarding the scanning parameters and imaging protocol, see Ref. [24].

2.4. Pre-processing

Pre-processing of the structural data was performed using the Computational Anatomy Toolbox [25] for Statistical Parametric Mapping (SPM) software (Wellcome Trust Center for Neuroimaging, London, UK) in Matlab R2019a [26]. Structural volumes were first skull-stripped and segmented into gray matter (GM), white matter, and cerebrospinal fluid (CSF). With this segmentation, we also calculated each participant's total intracranial volume (TIV). Each segmented gray matter map was then normalized to the Montreal Neurological Institute (MNI) 1.5 mm template using Diffeomorphic Anatomical Registration using Exponentiated Lie algebra (DARTEL) registration [27] and smoothed with an 8 mm³ full-width at half-maximum (FWHM) gaussian kernel to improve the signal-to-noise (SNR) ratio.

Pre-processing of the functional neuroimaging data and the calculation of functional imaging parameters was performed using SPM12 and the Rest Software toolbox in Matlab [28]. First, we removed the first 10 time-points in the functional volumes to achieve steady-state magnetic signal and account for the participant's situational adaptation. Subsequently, the scans were realigned, coregistered to the structural scan, normalized to Montreal Neurological Institute (MNI) space, resampled to 3 mm isotropic resolution and smoothed with a 6 mm³ full-width-at-half-maximum (FWHM) kernel. Smoothing was performed before fALFF/FC and after ReHo/DC calculation to increase the signal-tonoise ratio. Additionally, nuisance covariate regression was performed with Friston's 24 head-motion parameters, white matter and CSF signal. Lastly, the volumes were bandpass filtered to only include the functional signal at 0.01–0.08 Hz.

2.5. Functional measures

For fALFF, each voxel's time series was converted to the corresponding fALFF value using the standard calculation procedure [29]. For ReHo, we used the non-smoothed volumes and calculated the Kendall coefficient of concordance (KCC) by voxel-wise comparison of each voxel's time series to its 27 nearest-neighbors and subsequently smoothed with a 6 mm FWHM kernel.

For DC, we calculated the correlation of each voxel's time course within a standard MNI gray matter mask with the time course of all other (gray matter) voxels in the brain. Binarized Pearson correlation values above a set threshold of >0.25 were included to calculate a correspondence map for all voxels and smoothed with a 6 mm kernel. Functional connectomics was performed using 116 regions-of-interest (ROI) from the Automatic Anatomical Labeling (AAL) atlas. Each participant's difference matrix of the connectivity matrices of both time-points was used in the Network-Based Statistics (NBS) toolbox [30] in Matlab.

For functional connectivity, the mean time-series was extracted from the cluster that showed the largest structural change in the VBM analysis, defined as a sphere with a 12 mm radius around the highest statistical peak. A Pearson correlation coefficient between the region's time-series and each voxel's time course outside the seed region was calculated. Fisher's r-to-z transformation was applied to the correlation map.

2.6. Statistical analysis

Clinical MADRS score pre- and post ECT and demographic variables between groups were compared using a Chi-Squared Test and Wilcoxon Signed-Rank Sum test in R (R Core Team, 2021) with an α of 0.05.

For unimodal statistical analysis of structural and functional brain changes following ECT, we used factorial ANOVAs in SPM12 with the factors time (before ECT, 1–2 weeks after ECT) and group (responders, non-responders, healthy controls), where clinical response was defined as \geq 50% reduction in MADRS-scores, and accounted for the covariates age, sex, treatment site, electrode location (right unilateral, bitemporal, or bifrontal), number of ECT sessions, and additionally TIV for VBM. We employed whole-brain family wise error (FWE) rate correction for multiple voxel-wise comparisons using threshold-free cluster enhancement (TFCE) at a significance threshold of 0.05. Two planned Helmert contrasts were used to assess 1) differences over time between both ECT groups and healthy controls and 2) differences over time within the ECT group between clinical responders vs. non-responders.

Correlation analysis between brain changes in structure/function and clinical improvement were performed with multiple linear regression analyses in SPM using the difference map post-pre for the VBM and functional data, and relevant clinical variables (MADRS score reductions, controlling for the same variables as described above).

For functional connectomics, we conducted a one-way ANOVA in the NBS toolbox to test for any group-specific differences in network FC over time (T-threshold: 3.1, 5000 permutations, $\alpha = 0.05$, results calculated based on network extent).

2.7. Multimodal neuroimaging data analysis

Correlations between structural and functional brain changes were assessed with linear regression models using the VoxelStats package in Matlab [31]. We assessed relations between structural and functional changes for each functional measure separately with the following linear model:

$$\begin{split} \Delta Functional_{[n^*v]} \sim & \beta_0 + \beta_1 * \Delta VBM_{[n^*v]} + \beta_2 *Age_{[n^*1]} + \beta_3 *Sex_{[n^*1]} \\ & + \beta_4 *Site_{[n^*1]} + \beta_5 *EP_{[n^*1]} + \beta_6 *Sessions_{[n^*1]} \end{split}$$

Where n is the total number of patients (88), v is the number of voxels in the imaging modality, EP is electrode placement and sessions is the number of sessions. Whole brain statistical inference was performed on the basis of Random Field Theory (RFT) on the cluster-level using a cluster-defining threshold of p < 0.001 (p < 0.05, FWE-corrected).

3. Results

3.1. Group demographics

The patient group had a significantly lower median age (51.5, IQR = 22.8) than the healthy control group (61, IQR = 12, p = 0.002). There were no significant differences in sex between the two groups (X^2 (2) =.11, p = 0.915). The Wilcoxon Signed-Rank Test confirmed that MADRS scores were significantly lower after (median = 14.6, IQR = 20.5) than before ECT (median = 34, IQR = 11.6)), p = <0.001. For full group demographics, see Table 1.

3.2. Unimodal analysis

The group x time interaction VBM analysis revealed widespread increases in GM volume in patients following ECT compared to controls. One large cluster of 310846 voxels with the peak in the right parahippocampal gyrus extended bilaterally to the thalamus, left parahippocampal gyrus, midfrontal areas, superior parietal lobe, and occipital and cerebellar areas. Additional smaller clusters were widely distributed in the brain (see Fig. 1 and Table 2).

Table 1

Group demographics of patients (n = 88) and healthy controls (n = 27). Table includes Age, Sex, Diagnosis (MDD with/without psychotic symptoms (MDD+/-), bipolar disorder (BP)), MADRS scores, Clinical Response (>50% reduction in clinical scores), electrode location stimulation, and mean number of ECT sessions.

	Site 1	Site 2	Site 3	Site 4	Controls
Age	41.1 ± 13.8	63.8 ± 10.4	48.9 ± 13.7	49.3 ± 10.1	60.7 ± 8
Sex	19 F/22 M	10 F/19 M	5 F/3 M	5 F/5 M	11 F/16 M
Diagnosis	34 MDD-/7 BP	19 MDD-/10 MDD+	6 MDD-/2 BP	7 MDD-/3 MDD+	_
MADRS (Pre/Post)	$(23.9 \pm 5.5)/(22.9 \pm 13.3)$	$(24.2 \pm 6.3)/(8.7 \pm 8.3)$	$(29.9 \pm 7.2)/(16.3 \pm 12.7)$	$(22.6 \pm 6.4)/(20.8 \pm 8.6)$	_
Clinical Response (yes/no)	17/24	24/5	6/2	4/6	_
Electrode Location Stimuli (RUL/BIT/BIF)	40/13/1	27/5/0	2/0/6	0/10/0	_
Mean no. of sessions	11.1 ± 3	10.7 ± 2.5	7 ± 3	19.6 ± 5.8	_
Mean Head Motion (FD)	0.10 ± 0.04	0.13 ± 0.06	0.10 ± 0.03	0.07 ± 0.02	0.16 ± 0.07

The comparison between clinical responders and non-responders revealed no significant differences in gray matter increase.

Remarkably, the group x time interaction revealed no significant differences in functional changes between patients and HC for fALFF, ReHo, DC, and functional connectomics. FC changes following ECT were assessed by placing the seed for the FC analysis in the highest statistical peak in the right (para)hippocampus. The group x time interaction showed no significant changes in functional connectivity between patients and controls. The group x time interaction between responders and non-responders neither revealed significant differences for any of the functional measures.

We further investigated whether these null findings were related to variability in disease diagnosis, stimulation location, and differences across research sites. When patients with psychotic symptoms and bipolar affective disorder were excluded from the analyses, no significant group x time effects were observed. This was the same when the analyses were restricted to patients receiving RUL ECT (see Table S1). A factorial ANOVA with site as factor showed no significant differences in functional changes between treatment sites. Furthermore, to investigate whether there were any observable longitudinal brain changes in patients at all that were common among responders and non-responders, we compared the functional measures before and after treatment across both patient groups. However, none of the results from this contrast on any of the functional measures in the patient group survived statistical correction for multiple comparisons.

Additionally, to explore whether the level of clinical improvement was related to changes in brain structure and function, we performed unimodal regression analyses between post-pre MADRS scores and post-pre ECT brain difference maps with age, sex, research site, electrode location, and number of sessions as covariates. These analyses did not reveal any significant relation with clinical improvement for any of the structural and functional measures. To further explore the possible relation to clinical improvement, we restricted the sample to patients that were in clinical remission after ECT (MADRS score of <10). This analysis showed a smaller, but still global increase in gray matter volume without any functional changes (see Table S2).

Finally, to evaluate whether the failure to observe functional changes after ECT was due to low test-retest reliability of fMRI, we performed intraclass correlation (ICC) analyses. Test-retest of VBM was high, with ICC values in 79% of the voxels reaching >0.75

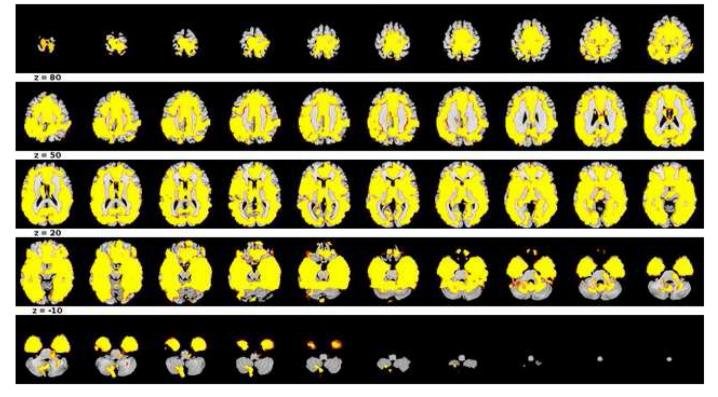

Fig. 1. Structural gray matter increases in the brain of patients following ECT compared to longitudinal data of healthy controls.

Table 2

Gray matter increases over time in patients receiving ECT compared to healthy controls. Table displays the specific brain region based on the AAL atlas, cluster extent (number of voxels with >5 reported in the table), FWE-corrected p-value, TFCE value, statistical Z-value and MNI coordinates.

Brain Region	Extent	p (FWE-corr)	TFCE	Z-value	MNI coordinates (mm)		
					x	У	Z
ParaHippocampal_R	310846	<0.001	23347.58	3.35	28	2	-28
Hippocampus_R		<0001	22644.34	3.35	21	-6	-21
Hippocampus_R		<0001	21679.49	3.35	32	-6	-18
Cerebelum_10_L	27	0.003	840.7	3.04	-12	-28	-45
ParaHippocampal_L	20	0.004	810.07	2.95	-8	-22	-21
Parietal_Inf_R	7	0.007	253.99	2.23	57	-57	48
Frontal_Mid_L	7	0.007	252.32	2.27	-40	48	32
Cerebelum_Crus2_R	251	0.007	245.18	2.37	0	-93	-24
Cerebelum_Crus2_L		0.008	223.03	2.15	-2	-86	-21
Cerebelum_Crus2_L		0.009	208.38	2.16	-10	-94	-26

(excellent) [32]. Test-retest for functional measures was lower, though still remained acceptable with 13–44% of voxel with fair (ICC>0.4), 8–29% of voxels with good (ICC>0.6), and 6–20% of voxels with excellent (ICC>0.75) test-retest reliability, with the lowest ICCs for ALFF and highest ICCs for FC (see Supplementary Table S3 and Fig. S2).

After extracting the mean changes in structural and functional values of these clusters, we found no significant correlation between gray-matter related changes in fALFF and DC functional values with symptom improvement.

3.3. Multimodal analysis

To assess the correlation between the structural change and functional changes in every voxel independently, we performed additional multimodal analyses. This analysis showed small clusters of significant correlations between changes in gray matter volume and various functional parameters.

First, the gray matter increase in the striatum (caudate nucleus and nucleus accumbens) showed relations with a reduction in DC in this area. Furthermore, the gray matter change in a small cluster in the left fusiform gyrus was related to an increase in fALFF in the same area. Both the left and right supplementary motor area (SMA) showed similar relations between the gray matter increase and fALFF increase (see Fig. 2).

4. Discussion

In this longitudinal multicenter study, we investigated the influence of ECT on brain structure and function in severely depressed patients. The structural VBM analysis showed widespread increases in GM volume with the peak in the right hippocampal area. Strikingly, we did not observe a consistent change in brain function as measured with resting-state fALFF, ReHo, DC, functional connectomics or hippocampal connectivity. Despite the lack of consistent functional changes, we did find a correlation between the volume increase and distinct changes in local activity in the striatum, fusiform gyrus, and bilateral SMA.

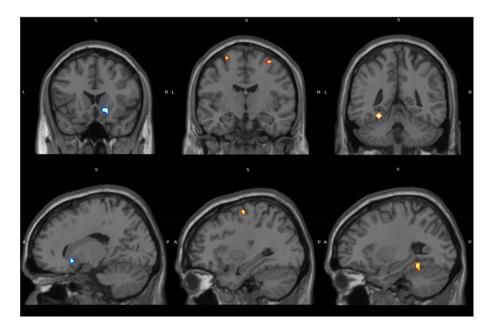

Fig. 2. Significant relations between gray matter volume increase and DC decrease in the right ventral striatum (blue, left) and ALFF increase in the bilateral SMA (red, middle) and left fusiform gyrus (red,right). (For interpretation of the references to colour in this figure legend, the reader is referred to the Web version of this article.)

4.1. Structural brain changes

Many studies over the past years have attempted to get better insight into the working mechanism of ECT for depressive symptoms on the structural, functional, and clinical level. Both animaland human studies point to an effect of ECT on structural gray matter increases in many regions [8,33,34], but other studies have not always been able to find relations between this structural increase of brain volumes and clinical improvement [5,12,14,35]. In our study, increase in regional brain volume was not confined to the hippocampus and/or medial temporal lobe, as was suggested by the initial studies [4,5,10]. Similar to a recent anatomical parcellation study from GEMRIC [14], the structural increase in patients receiving ECT was widely distributed across the brain. The fact that the highest statistical peak was found in the right hippocampal area could be attributed to the electrode placement and coinciding electric field strength [36-39]. This could be due to the majority of the patient sample used in this study receiving RUL stimulation, as was also suggested by our analysis with RUL patients only.

Again, in line with the previous report from GEMRIC, the largescale volume increase was not related to clinical response, as indicated by both the factorial ANOVA and multiple regression analysis. While this is in line with aforementioned studies failing to find relations between structural volume increase and symptom improvement, it remains puzzling how these robust structural brain changes seem to have no effect on the depressive mood severity scores. Therefore, our goal was to examine the effect of functional brain changes as well.

4.2. Functional brain changes

Perhaps even more puzzling is the fact that functional measures of local and global synchronization seem largely unaffected by large-scale structural brain volume increases, since no changes in any functional parameter were observed in our patients following ECT, even after controlling for treatment response, treatment site difference, electrode placement, and the number of ECT sessions in the course. In other words, ECT does not seem to cause any consistent changes in the brain on the local level (as measured by fALFF and ReHo), nor on the global network-like level (as measured by DC, and seed-based/network-based FC).

This is not in line with previous (small-scale) fMRI studies reporting functional changes in frontal areas and a normalization of hippocampal connectivity following ECT [15,17,19,38]. It should be noted that some of the aforementioned studies lacked a control group in their analyses. This makes it uncertain whether these (connectivity) results were due to clinical effects or test-retest effects commonly seen in longitudinal resting-state fMRI studies [39–41]. However, our intraclass correlation analysis showed fair to excellent test-retest reliability for many brain regions and functional measures. Thus although test-retest reliability of our fMRI data was lower than for structural MRI, this does not appear to explain the absence of functional changes following ECT.

Additionally, these aforementioned studies may have reported findings that generalize poorly due to their low sample size [42]. Importantly, we adopted a more stringent statistical correction and corrected for multiple voxel-wise comparisons across the whole brain, while other studies typically restricted their analysis to particular ROIs. We chose our approach because of the previously reported global effects of ECT on brain structure [14], which we expected to be related to brain-wide changes in brain function. While we consider the stringent correction for multiple comparisons a strength of our study, this approach does not exclude the possibility that smaller effects exist that do not withstand wholebrain correction.

4.3. Multimodal functional analysis

While our unimodal analyses did not detect consistent changes in brain function, our multimodal analysis did show a relation between gray matter increases and striatal DC reductions, and an association between gray matter increases and increases in ALFF in the bilateral SMA and left fusiform gyrus. While the average change in ALFF and DC in these regions did not correlate with symptom improvement, these regions have shown relevance for depressive disorders. The striatum (consisting of the caudate nucleus, putamen, and nucleus accumbens) is involved in reward processing, and aberrant function of the reward circuitry is considered a trait of depressive disorders [43], presumably related to altered striatal function [44,45]. This could also explain why the ventral striatum is an effective target for neurosurgical treatment of depressive disorders [46].

While less is known about the role of the SMA and fusiform gyrus in depressive disorders, a reduction of SMA volume has previously been reported [47], as well as activity normalization of the SMA following pharmacological treatment [48] which could be related to the psychomotor retardation often seen in depressed patients [49]. Similarly, FC of the fusiform gyrus with sensorimotor areas has shown to be reduced in major depressive disorder [50,51] and fusiform gyrus structure could be related to emotional behavior in depression [52].

Thus, while ECT showed no consistent changes in brain function, these analyses suggest that the changes in brain function are dependent on the extent of gray matter increases.

4.4. Limitations

The null results of this study have to be considered in light of certain limitations. One important aspect is the composition of our sample. The healthy control sample was smaller (n = 27) and significantly older, and we corrected for variation in age by including it as covariate in the analyses. Although this may have masked more subtle effects, this did not preclude the detection of robust brain-wide changes in GM. Additionally, the patient sample used in this study consisted of multiple diagnoses (MDD with and without psychotic symptoms, bipolar disorder), which could have limited the interpretability of our findings and also decreased our statistical power. Also, the neuroimaging data came from different scanners and treatment sites. While all patients were scanned within one week after the last ECT-session, there still will have been some variability between time-points. However, we did not find evidence that either site or diagnosis affected our results, indicating that these results were not due to differences in scanner type, sample characteristics, and time-point after the last ECT session.

A more plausible explanation for our null findings could be that resting-state fMRI is not very sensitive to detect functional effects of ECT. Although the resting-state data used in this study was not optimal and limited by the relatively minimal acquisition time (6–8 min), and the fact that the effects of ECT on resting-state activity could occur during the entire ECT-course instead of within one week after the last session, it may be possible that BOLD-signal fluctuations are just not always sensitive to ECT effects on brain function, or that functional measures are impacted by the large scale gray matter increases during preprocessing [53].

Rather, ECT effects could more accurately be studied in brain activity measures such as specific EEG frequency bands, which are more analogous to the ictal mechanism behind ECT and have shown connectivity changes between frequencies in frontocentral and default mode networks [54–56]. The biological processes occurring during and after ECT may also involve other processes such as molecular neurotransmission effects, since alterations in

serotonergic 5-HT1A and 5-HT2A receptor binding and transmission following ECT have been reported, both in the hippocampus and frontal affective areas [57,58]. As a result, resting-state fMRI data may not accurately reflect the therapeutic effects of ECT. While this multi-modal study aimed to find relations between structural and functional changes in the brain following ECT, future multimodal studies may uncover the relation between brain activity as measured by EEG and fMRI in patients receiving ECT.

Altogether, the group-level null findings in this study are unable to explain the working mechanisms of ECT on a structural or functional level, since structural brain changes seem largely unrelated to changes in brain function and clinical scores. In fact, brain activity as measured with BOLD-signal fluctuations seems almost entirely independent of underlying gray matter structure or subjective mood, since our results show that both brain structure and depressive scores can change drastically while the BOLD-signal during resting-state fMRI acquisition does not change. While we did find an association between structural and functional changes, indicating that functional changes are dependent on ECT-related changes in brain structure, the detected clusters were small and did not correlate with clinical improvement.

In conclusion, this multicenter study with a relatively large sample confirmed that ECT leads to wide-spread increases in gray matter volume. However, this was not accompanied by consistent changes in various measures of brain function, and not related to clinical improvement. Our multimodal analysis did reveal an association between the increase in brain volume and changes in regional activity measures, indicating that structural brain changes have only minimal functional consequences on the brain-systems level.

CRediT authorship contribution statement

L.A. van de Mortel: Conceptualization, Methodology, Software, Validation, Formal analysis, Investigation, Writing – original draft, Visualization, Project administration. W.B. Bruin: Software, Resources, Data curation, Writing – review & editing. R.M. Thomas: Conceptualization, Writing – review & editing. C. Abbott: Resources, Writing – review & editing, Funding acquisition. M. Argyelan: Resources, Writing – review & editing, Funding acquisition. P. van Eijndhoven: Resources, Writing – review & editing. K.L. Narr: Resources, Writing – review & editing, Funding acquisition. I. Tendolkar: Resources, Writing – review & editing. J.P.A.J. Verdijk: Resources, Writing – review & editing. J.P.A.J. Verdijk: Resources, Writing – review & editing. J.A. van Waarde: Resources, Writing – review & editing. H. Bartsch: Conceptualization, Writing – review & editing. L. Oltedal: Resources, Data curation, Writing – review & editing, Funding acquisition.

Declaration of interests

The authors declare that they have no known competing financial interests or personal relationships that could have appeared to influence the work reported in this paper.

Acknowledgements

This study was funded by the Western Norway Regional Health Authority (Grant Numbers 911986 and 912238) and the National Institute for Mental Health (NIMH, USA, Grant Numbers MH125126, MH119616, MH092301 and MH110008). The authors declare no competing financial interests or any other conflict of interest.

Appendix A. Supplementary data

Supplementary data to this article can be found online at https://doi.org/10.1016/j.brs.2022.07.053.

References

- Tørring N, Sanghani SN, Petrides G, Kellner CH, Østergaard SD. The mortality rate of electroconvulsive therapy: a systematic review and pooled analysis. Acta Psychiatr Scand 2017;135(5):388–97. https://doi.org/10.1111/ acps.12721.
- [2] Hermida AP, Glass OM, Shafi H, McDonald WM. Electroconvulsive therapy in depression. Psychiatr Clin 2018;41(3):341–53. https://doi.org/10.1016/ j.psc.2018.04.001.
- [3] Gazdag G, Ungvari GS. Electroconvulsive therapy: 80 years old and still going strong. World J Psychiatr 2019;9(1):1–6. https://doi.org/10.5498/wjp.v9.i1.1.
- [4] Nordanskog P, Dahlstrand U, Larsson MR, Larsson E-M, Knutsson L, Johanson A. Increase in hippocampal volume After electroconvulsive therapy in patients with depression. J ECT 2010;26(1):62-7. https://doi.org/10.1097/ yct.0b013e3181a95da8.
- [5] Joshi SH, Espinoza RT, Pirnia T, Shi J, Wang Y, Ayers B, Leaver A, Woods RP, Narr KL. Structural plasticity of the Hippocampus and amygdala induced by electroconvulsive therapy in major depression. Biol Psychiatr 2016;79(4): 282–92. https://doi.org/10.1016/j.biopsych.2015.02.029.
- [6] Bouckaert F, Sienaert P, Obbels J, Dols A, Vandenbulcke M, Stek M, Bolwig T. ECT: its brain enabling effects: a review of electroconvulsive therapy-induced structural brain plasticity. J ECT 2014;30(2):143–51. https://doi.org/10.1097/ YCT.000000000000129.
- [7] Rotheneichner P, Lange S, O'Sullivan A, Marschallinger J, Zaunmair P, Geretsegger C, Aigner L, Couillard-Despres S. Hippocampal neurogenesis and antidepressive therapy: shocking relations. Neural Plast 2014;2014. https:// doi.org/10.1155/2014/723915.
- [8] Nuninga JO, Mandl RCW, Boks MP, Bakker S, Somers M, Heringa SM, Nieuwdorp W, Hoogduin H, Kahn RS, Luijten P, Sommer IEC. Volume increase in the dentate gyrus after electroconvulsive therapy in depressed patients as measured with 7T. Mol Psychiatr 2020;25(7):1559–68. https://doi.org/ 10.1038/s41380-019-0392-6.
- [9] Van Den Bossche MJA, Emsell L, Dols A, Vansteelandt K, De Winter F-L, Van den Stock J, Sienaert P, Stek ML, Bouckaert F, Vandenbulcke M. Hippocampal volume change following ECT is mediated by rs699947 in the promotor region of VEGF. Transl Psychiatry 2019;9(9). https://doi.org/10.1038/s41398-019-0530-6.
- [10] Ota M, Noda T, Sato N, Okazaki M, Ishikawa M, Hattori K, Hori H, Sasayama D, Teraishi T, Sone D, Kunugi H. Effect of electroconvulsive therapy on gray matter volume in major depressive disorder. J Affect Disord 2015;186: 186–91. https://doi.org/10.1016/j.jad.2015.06.051.
- [11] Nordanskog P, Larsson MR, Larsson E-M, Johanson A. Hippocampal volume in relation to clinical and cognitive outcome after electroconvulsive therapy in depression. Acta Psychiatr Scand 2013;129(4):303-11. https://doi.org/ 10.1111/acps.12150.
- [12] Oltedal L, Narr KL, Abbott C, Anand A, Argyelan M, Bartsch H, Dannlowski U, Dols A, van Eijndhoven P, Emsell L, Erchinger VJ, Espinoza R, Hahn T, Hanson LG, Hellemann G, Jorgensen MB, Kessler U, Oudega ML, Paulson OB, Redlich R. Volume of the human Hippocampus and clinical response following electroconvulsive therapy. Biol Psychiatr 2018;84(8):574–81. https://doi.org/ 10.1016/j.biopsych.2018.05.017.
- [13] Mulders P, Llera A, Beckmann CF, Vandenbulcke M, Stek M, Sienaert P, Redlich R, Petrides G, Oudega ML, Oltedal L, Oedegaard KJ, Narr KL, Magnusson PO, Kessler U, Jorgensen A, Espinoza R, Enneking V, Emsell L, Dols A, Dannlowski U, et al. Structural changes induced by electroconvulsive therapy are associated with clinical outcome. Brain Stimul 2020;13(3): 696–704. https://doi.org/10.1016/j.brs.2020.02.020.
- [14] Ousdal OT, Argyelan M, Narr KL, Abbott C, Wade B, Vandenbulcke M, Urretavizcaya M, Tendolkar I, Takamiya A, Stek ML, Soriano-Mas C, Redlich R, Paulson OB, Oudega ML, Opel N, Nordanskog P, Kishimoto T, Kampe R, Jorgensen A, Hanson LG. Brain changes induced by electroconvulsive therapy are broadly distributed. Biol Psychiatr 2020;87(5):451–61. https://doi.org/ 10.1016/j.biopsych.2019.07.010.
- [15] Liu Y, Du L, Li Y, Liu H, Zhao W, Liu D, Zeng J, Li X, Fu Y, Qiu H, Li X, Qiu T, Hu H, Meng H, Luo Q. Antidepressant effects of electroconvulsive therapy correlate with subgenual anterior cingulate activity and connectivity in depression. Med 2015;94(45):e2033. https://doi.org/10.1097/md.00000000002033.
- [16] Kong XM, Xu SX, Sun Y, Wang KY, Wang C, Zhang J, Xia JX, Zhang L, Tan BJ, Xie XH. Electroconvulsive therapy changes the regional resting state function measured by regional homogeneity (ReHo) and amplitude of low frequency fluctuations (ALFF) in elderly major depressive disorder patients: an exploratory study. Psychiatry research. Neuroimaging 2017;264:13–21. https:// doi.org/10.1016/j.pscychresns.2017.04.001.
- [17] Zhang T, He K, Bai T, Lv H, Xie X, Nie J, Xie W, Zhu C, Wang K, Tian Y. Altered neural activity in the reward-related circuit and executive control network associated with amelioration of anhedonia in major depressive disorder by electroconvulsive therapy. Prog Neuro Psychopharmacol Biol Psychiatr 2021;109(264):110193. https://doi.org/10.1016/j.pnpbp.2020.110193.

- [18] Bai T, Wei Q, Zu M, et al. Functional plasticity of the dorsomedial prefrontal cortex in depression reorganized by electroconvulsive therapy: Validation in two independent samples. Hum Brain Mapp 2019;40:465–73. https://doi.org/ 10.1002/hbm.24387.
- [19] Abbott CC, Jones T, Lemke NT, Gallegos P, McClintock SM, Mayer AR, Bustillo J, Calhoun VD. Hippocampal structural and functional changes associated with electroconvulsive therapy response. Transl Psychiatry 2014;4(11):e483. https://doi.org/10.1038/tp.2014.124.
- [20] Qi S, Abbott CC, Narr KL, Jiang R, Upston J, McClintock SM, Espinoza R, Jones T, Zhi D, Sun H, Yang X, Sui J, Calhoun VD. Electroconvulsive therapy treatment responsive multimodal brain networks. Hum Brain Mapp 2020;41(7): 1775–85. https://doi.org/10.1002/hbm.24910.
- [21] Michael AM, Baum SA, White T, Demirci O, Andreasen NC, Segall JM, Jung RE, Pearlson G, Clark VP, Gollub RL, Schulz SC, Roffman JL, Lim KO, Ho BC, Bockholt HJ, Calhoun VD. Does function follow form?: methods to fuse structural and functional brain images show decreased linkage in schizophrenia. Neuroimage 2010;49(3):2626–37. https://doi.org/10.1016/ j.neuroimage.2009.08.056.
- [22] Calhoun VD, Sui J. Multimodal fusion of brain imaging data: a key to finding the missing link(s) in complex mental illness. Biol psychiatry. Cognitive neurosci neuroimaging 2016;1(3):230–44. https://doi.org/10.1016/ j.bpsc.2015.12.005.
- [23] Mueller S, Keeser D, Samson AC, Kirsch V, Blautzik J, et al. Convergent findings of altered functional and structural brain connectivity in individuals with high functioning autism: a multimodal MRI study. PLoS One 2013;8(6):e67329. https://doi.org/10.1371/journal.pone.0067329.
- [24] Oltedal L, Bartsch H, Sørhaug OJE, Kessler U, Abbott C, Dols A, Stek ML, Ersland L, Emsell L, van Eijndhoven P, Argyelan M, Tendolkar I, Nordanskog P, Hamilton P, Jorgensen MB, Sommer IE, Heringa SM, Draganski B, Redlich R, Dannlowski U. The Global ECT-MRI Research Collaboration (GEMRIC): establishing a multi-site investigation of the neural mechanisms underlying response to electroconvulsive therapy. Neuroimage: Clin 2017;14(14): 422–32. https://doi.org/10.1016/j.nicl.2017.02.009.
- [25] Cat12 version 12.7. http://www.neuro.uni-jena.de/cat/.
- [26] MATLAB and Statistics toolbox release. Natick, MA,US: The MathWorks, Inc.; 2019a.
- [27] Ashburner J. A fast diffeomorphic image registration algorithm. Neuroimage 2007;38(1):95–113. https://doi.org/10.1016/j.neuroimage.2007.07.007.
- [28] Song X-W, Dong Z-Y, Long X-Y, Li S-F, Zuo X-N, Zhu C-Z, He Y, Yan C-G, Zang Y-F. REST: a toolkit for resting-state functional magnetic resonance imaging data processing. PLoS One 2011;6(9):e25031. https://doi.org/ 10.1371/journal.pone.0025031.
- [29] Zou Q-H, Zhu C-Z, Yang Y, Zuo X-N, Long X-Y, Cao Q-J, Wang Y-F, Zang Y-F. An improved approach to detection of amplitude of low-frequency fluctuation (ALFF) for resting-state fMRI: fractional ALFF. J Neurosci Methods 2008;172(1):137–41. https://doi.org/10.1016/j.jneumeth.2008.04.012.
- [30] Zalesky A, Fornito A, Bullmore ET. Network-based statistic: identifying differences in brain networks. Neuroimage 2010;53(4):1197–207. https:// doi.org/10.1016/j.neuroimage.2010.06.041.
- [31] Mathotaarachchi S, Wang S, Shin M, Pascoal TA, Benedet AL, Kang MS, et al. VoxelStats: a MATLAB package for multi-modal voxel-wise brain image analysis. Front Neuroinf 2016;10:20.
- [32] Cicchetti DV. Guidelines, criteria, and rules of thumb for evaluating normed and standardized assessment instruments in psychology. Psychol Assess 1994;6(4):284.
- [33] Pirnia T, Joshi SH, Leaver AM, Vasavada M, Njau S, Woods RP, Espinoza R, Narr KL. Electroconvulsive therapy and structural neuroplasticity in neocortical, limbic and paralimbic cortex. Transl Psychiatry 2016;6(6):e832. https:// doi.org/10.1038/tp.2016.102.
- [34] Levy MJF, Boulle F, Steinbusch HW, van den Hove DLA, Kenis G, Lanfumey L. Neurotrophic factors and neuroplasticity pathways in the pathophysiology and treatment of depression. Psychopharmacology 2018;235(8):2195–220. https://doi.org/10.1007/s00213-018-4950-4.
- [35] Yamasaki S, Aso T, Miyata J, Sugihara G, Hazama M, Nemoto K, Yoshihara Y, Matsumoto Y, Okada T, Togashi K, Murai T, Takahashi H, Suwa T. Early and late effects of electroconvulsive therapy associated with different temporal lobe structures. Transl Psychiatry 2020;10(1):344. https://doi.org/10.1038/s41398-020-01025-8.
- [36] Fridgeirsson EA, Deng Z-D, Denys D, van Waarde JA, van Wingen GA. Electric field strength induced by electroconvulsive therapy is associated with clinical outcome. Neuroimage: Clin 2021;30(30):102581. https://doi.org/10.1016/ j.nicl.2021.102581.
- [37] Takamiya A, Bouckaert F, Laroy M, Blommaert J, Radwan A, Khatoun A, Deng Z-D, Mc Laughlin M, Van Paesschen W, De Winter F-L, Van den Stock J, Sunaert S, Sienaert P, Vandenbulcke M, Emsell L. Biophysical mechanisms of electroconvulsive therapy-induced volume expansion in the medial temporal lobe: a longitudinal in vivo human imaging study. Brain Stimul 2021;14(4): 1038–47. https://doi.org/10.1016/j.brs.2021.06.011.
- [38] Sun H, Jiang R, Qi S, Narr KL, Wade BS, Upston J, Espinoza R, Jones T, Calhoun VD, Abbott CC, Sui J. Preliminary prediction of individual response to electroconvulsive therapy using whole-brain functional magnetic resonance

imaging data. NeuroImage. Clin 2020;26:102080. https://doi.org/10.1016/ j.nicl.2019.102080.

- [39] Zuo X-N, Xing X-X. Test-retest reliabilities of resting-state FMRI measurements in human brain functional connectomics: a systems neuroscience perspective. Neurosci Biobehav Rev 2014;45(45):100–18. https://doi.org/ 10.1016/j.neubiorev.2014.05.009.
- [40] Conwell K, von Reutern B, Richter N, Kukolja J, Fink GR, Onur OA. Test-retest variability of resting-state networks in healthy aging and prodromal Alzheimer's disease. Neuroimage : Clin 2018;19(19):948–62. https://doi.org/ 10.1016/j.nicl.2018.06.016.
- [41] Holiga Š, Sambataro F, Luzy C, Greig G, Sarkar N, Renken RJ, Marsman J-BC, Schobel SA, Bertolino A, Dukart J. Test-retest reliability of task-based and resting-state blood oxygen level dependence and cerebral blood flow measures. PLoS One 2018;13(11):e0206583. https://doi.org/10.1371/ journal.pone.0206583.
- [42] Cremers HR, Wager TD, Yarkoni T. The relation between statistical power and inference in fMRI. PLoS One 2017;12(11):e0184923. https://doi.org/10.1371/ journal.pone.0184923.
- [43] Cléry-Melin M, Jollant F, Gorwood P. Reward systems and cognitions in major depressive disorder. CNS Spectr 2019;24(1):64-77. https://doi.org/10.1017/ S1092852918001335.
- [44] Gabbay V, Ely BA, Li Q, Bangaru SD, Panzer AM, Alonso CM, Castellanos FX, Milham MP. Striatum-based circuitry of adolescent depression and anhedonia. J Am Acad Child Adolesc Psychiatry 2013;52(6):628–41. https:// doi.org/10.1016/j.jaac.2013.04.003. e13.
- [45] Hahn A, Haeusler D, Kraus C, Höflich AS, Kranz GS, Baldinger P, Savli M, Mitterhauser M, Wadsak W, Karanikas G, Kasper S, Lanzenberger R. Attenuated serotonin transporter association between dorsal raphe and ventral striatum in major depression. Hum Brain Mapp 2014;35(8):3857–66. https:// doi.org/10.1002/hbm.22442.
- [46] Dandekar M, Fenoy A, Carvalho A, et al. Deep brain stimulation for treatmentresistant depression: an integrative review of preclinical and clinical findings and translational implications. Mol Psychiatr 2018;23:1094–112. https:// doi.org/10.1038/mp.2018.2.
- [47] Zhang H, Li L, Wu M, Chen Z, Hu X, Chen Y, et al. Brain gray matter alterations in first episodes of depression: a meta-analysis of whole-brain studies. Neurosci Biobehav Rev 2016;60:43–50.
- [48] Chen MH, Li CT, Lin WC, Hong CJ, Tu PC, Bai YM, Cheng CM, Su TP. Persistent antidepressant effect of low-dose ketamine and activation in the supplementary motor area and anterior cingulate cortex in treatment-resistant depression: a randomized control study. J Affect Disord 2018;225:709–14. https://doi.org/10.1016/j.jad.2017.09.008.
- [49] Bennabi D, Vandel P, Papaxanthis C, Pozzo T, Haffen E. Psychomotor retardation in depression: a systematic review of diagnostic, pathophysiologic, and therapeutic implications. BioMed Res Int 2013:158746. https://doi.org/ 10.1155/2013/158746. 2013.
- [50] Chen C, Liu Z, Zuo J, Xi C, Long Y, Li MD, Ouyang X, Yang J. Decreased cortical folding of the fusiform gyrus and its hypoconnectivity with sensorimotor areas in major depressive disorder. J Affect Disord 2021;295:657–64. https:// doi.org/10.1016/j.jad.2021.08.148.
- [51] Wang J, Wei Q, Bai T, Zhou X, Sun H, Becker B, Tian Y, Wang K, Kendrick K. Electroconvulsive therapy selectively enhanced feedforward connectivity from fusiform face area to amygdala in major depressive disorder. Soc Cognit Affect Neurosci 2017;12(12):1983–92.
- [52] Hilland E, Landrø NI, Kraft B, Tamnes CK, Fried EI, Maglanoc LA, Jonassen R. Exploring the links between specific depression symptoms and brain structure: a network study. Psychiatr Clin Neurosci 2019;74(3):220–1.
- [53] Llera A, Wolfers T, Mulders P, Beckmann CF. Inter-individual differences in human brain structure and morphology link to variation in demographics and behavior. Elife 2019;8:e44443.
- [54] Scangos KW, Weiner RD, Coffey EC, Krystal AD. An electrophysiological biomarker that may predict treatment response to ECT. J ECT 2018;35(2): 95–102. https://doi.org/10.1097/yct.00000000000557.
- [55] Hill AT, Hadas I, Zomorrodi R, Voineskos D, Farzan F, Fitzgerald PB, Blumberger DM, Daskalakis ZJ. Modulation of functional network properties in major depressive disorder following electroconvulsive therapy (ECT): a resting-state EEG analysis. Sci Rep 2020;10(1). https://doi.org/10.1038/ s41598-020-74103-v.
- [56] Takamiya A, Hirano J, Yamagata B, Takei S, Kishimoto T, Mimura M. Electroconvulsive therapy modulates resting-state EEG oscillatory pattern and phase synchronization in nodes of the default mode network in patients with depressive disorder. Front Hum Neurosci 2019;13:1. https://doi.org/10.3389/ fnhum.2019.00001.
- [57] Lanzenberger R, Baldinger P, Hahn A, Ungersboeck J, Mitterhauser M, Winkler D, Micskei Z, Stein P, Karanikas G, Wadsak W, Kasper S, Frey R. Global decrease of serotonin-1A receptor binding after electroconvulsive therapy in major depression measured by PET. Mol Psychiatr 2012;18(1):93–100. https://doi.org/10.1038/mp.2012.93.
- [58] Baldinger P, Lotan A, Frey R, Kasper S, Lerer B, Lanzenberger R. Neurotransmitters and electroconvulsive therapy. J ECT 2014;30(2):116–21. https:// doi.org/10.1097/YCT.00000000000138.