Spine

Randomized Trial

OPEN

Amoxicillin Did Not Reduce Modic Change Edema in Patients With Chronic Low Back Pain

Subgroup Analyses of a Randomised Trial (the AIM Study)

Per M. Kristoffersen, MD,^{a,b} Nils Vetti, PhD,^{a,b} Lars Grøvle, PhD,^c Jens I. Brox, PhD,^{d,e} Lars C. Haugli Bråten, PhD,^f Margreth Grotle, PhD,^{fg} Anne Julsrud Haugen, PhD,^c Mads P. Rolfsen, MD,^{d,h} Anne Froholdt, PhD,ⁱ Jan S. Skouen, PhD,^{jk} Olav Lutro, MD,¹ Gunn H. Marchand, PhD,^{m,n} Audny Anke, PhD,^{o,p} John-Anker Zwart, PhD,^{df} Kjersti Storheim, PhD,^{fg} Jörg Assmus, PhD,^q and Ansgar Espeland, PhD^{a,b}

From the ^aDepartment of Radiology, Haukeland University Hospital, Bergen, Norway; ^bDepartment of Clinical Medicine, University of Bergen, Bergen, Norway; ^cDepartment of Rheumatology, Østfold Hospital Trust, Moss, Norway; ^dFaculty of Medicine, University of Oslo, Oslo, Norway; ^eDepartment of Physical Medicine and Rehabilitation, Oslo University Hospital HF, Oslo, Norway; ^fDivision of Clinical Neuroscience, Department of Research and Innovation, Oslo University Hospital, Oslo, Norway; ^gDepartment of Rehabilitation and Technology, Faculty of Health Science, OsloMet-Oslo Metropolitan University, Oslo, Norway; ^hDepartment of Orthopaedic Surgery, Oslo University Hospital, Oslo, Norway; Department of Physical Medicine and Rehabilitation, Drammen Hospital, Vestre Viken Hospital Trust, Drammen, Norway; ^jDepartment of Physical Medicine and Rehabilitation, Haukeland University Hospital, Helse Bergen HF, Bergen, Norway; ^kDepartment of Global Public Health and Primary Care, University of Bergen, Bergen, Norway; Department of Medicine, Stavanger University Hospital, Stavanger, Norway; ^mDepartement of Physical Medicine and Rehabilitation, St. Ŏlavs Hospital, Trondheim University Hospital, Trondheim, Norway; ⁿDepartement of Neuromedicine and Movement Science, Norwegian University of Science and Technology (NTNU), Trondheim, Norway; ^oDepartment of Rehabilitation, University Hospital of North Norway, Tromsø, Norway; PFaculty of Health Sciences, Department of Clinical Medicine, UiT The Arctic University of Norway, Tromsø, Norway; and ^qCentre for Clinical Research, Haukeland University Hospital, Bergen, Norway.

Acknowledgment date: February 17, 2022. First revision date: September 28, 2022. Acceptance date: October 5, 2022.

This study was approved by the Regional Committees for Medical Research Ethics in South-East Norway (ref. no. 2014/158).

The device(s)/drug(s) that is/are the subject of this manuscript is/are exempt from FDA or corresponding national regulations because: The Norwegian Medicines Agency (SLV; reference No 14/01368-11; EudraCT No 2013-004505-14) approved the use of amoxicillin in this trial before it started.

This study was funded by the Western Norway Regional Health Authority (grant nos. HV 911891 and HV 911938) and the South-East Norway Regional Health Authority (grant no. 2015-090).

The authors report no conflicts of interest.

Address correspondence and reprint requests to Per M. Kristoffersen, MD Department of Radiology, Haukeland University Hospital, Jonas Liesvei 65, Bergen 5021, Norway; E-mail: per.martin.kristoffersen@helse-bergen.no

Supplemental Digital Content is available for this article. Direct URL citations appear in the printed text and are provided in the HTML and PDF versions of this article on the journal's website, www.spinejournal.com.

This is an open access article distributed under the terms of the Creative Commons Attribution-Non Commercial-No Derivatives License 4.0 (CCBY-NC-ND), where it is permissible to download and share the work provided it is properly cited. The work cannot be changed in any way or used commercially without permission from the journal.

DOI: 10.1097/BRS.000000000004513

Study Design. Exploratory subgroup analyses of a randomised trial [Antibiotics in Modic changes (AIM) study].

Objective. The aim was to assess the effect of amoxicillin *versus* placebo in reducing Modic change (MC) edema in patients with chronic low back pain.

Summary of Background Data. The AIM study showed a small, clinically insignificant effect of amoxicillin on pain-related disability in patients with chronic low back pain and MC type 1 (edema type) on magnetic resonance imaging (MRI).

Materials and Methods. A total of 180 patients were randomised to receive 100 days of amoxicillin or placebo. MC edema was assessed on MRI at baseline and one-year follow-up. Per-protocol analyses were conducted in subgroups with MC edema on short tau inversion recovery (STIR) or T1/T2-weighted MRI at baseline. MC edema reductions (yes/ no) in STIR and T1/T2 series were analyzed separately. The effect of amoxicillin in reducing MC edema was analyzed using logistic regression adjusted for prior disk surgery. To assess the effect of amoxicillin *versus* placebo within the group with the most abundant MC edema on STIR at baseline ("STIR3" group), we added age, STIR3 (yes/no), and STIR3×treatment group (interaction term) as independent variables and compared the marginal means (probabilities of edema reduction).

Results. Compared to placebo, amoxicillin did not reduce MC edema on STIR (volume/intensity) in the total sample with edema on STIR at baseline (odds ratio 1.0, 95% Cl: 0.5, 2.0; n = 141) or within the STIR3 group (probability of edema reduction 0.69, 95% Cl: 0.47, 0.92 with amoxicillin and 0.61, 95% Cl: 0.43, 0.80 with placebo; n = 41). Compared with placebo, amoxicillin did not reduce MC edema in T1/T2 series (volume of the type 1 part of MCs) (odds ratio: 1.0, 95% Cl: 0.5, 2.3, n = 104). Edema declined in > 50% of patients in both treatment groups.

Conclusions. From baseline to one-year follow-up, amoxicillin did not reduce MC edema compared with placebo.

Key words: magnetic resonance imaging, spine, low back pain, amoxicillin, prospective studies, modic changes, infection, edema, randomized controlled trial, STIR

Level of Evidence. 2. Spine 2023;48:147–154

Amoxicillin and Modic Change Edema • Kristoffersen et al

odic changes (MCs) are magnetic resonance imaging (MRI) findings of signal changes in the vertebral bone marrow extending from the endplate. They are defined as type 1 (edema type, MC1), type 2 (fatty type, MC2), and type 3 (sclerotic type) based on T1-weighted and T2-weighted MRI.^{1,2} Evidence for a relationship between MCs and low back pain (LBP) is diverging.³⁻⁷ It has been proposed that MCs may be caused by endplate damage and a persistent inflammatory stimulus from an autoimmune response against intervertebral disk material and/or an occult infectious discitis.⁸ One theory is that MCs may develop from a low-grade infection in a previously disrupted neovascularized lumbar disk.9,10 Cutibacterium acnes is stated to be the most likely agent and the main target for treatment.¹⁰⁻¹³ However, this theory is disputed.^{14–16}

A Danish trial reported effect of 100 days' treatment with amoxicillin and clavulanic acid on clinical outcomes and MC volume in patients with chronic LBP and MC1.¹⁷ The Antibiotics in Modic changes (AIM) study¹⁸ found a much smaller, not clinically important effect of 100 days amoxicillin on pain-related disability (–2.3 points on the 0–24 Roland-Morris Disability Questionnaire, RMDQ) in patients with chronic LBP and MC1, and no effect in the MC2 group.¹⁹ A subsequent subgroup analysis suggested a larger effect of amoxicillin (–5.1 RMDQ points) in a small group with abundant MC edema at baseline ("STIR3" group, defined below), assessed using short tau inversion recovery (STIR) images, but the 95% CI for the effect estimate was wide (–8.2, –1.9), and there was no effect on LBP.²⁰

These findings in patients with MC edema on T1/T2 images (MC1) or on STIR make it relevant to clarify whether amoxicillin reduces MC edema, since the effect on MC1 reported in the Danish trial needs replication, and MC edema affected the effect of amoxicillin on disability in the AIM study. Edema is an essential part of inflammatory and infectious responses, and increased sensitivity to edema can make such processes easier to identify. STIR is more sensitive to edema than the T1/T2 series without fat suppression and can also show edema in MC2.^{21,22} The AIM study cohort underwent lumbar spine MRI with non-fat-suppressed T1/T2 images and STIR both at baseline and at oneyear follow-up. Here, we describe MRI findings at one year in each treatment group (amoxicillin or placebo). The main purpose of this exploratory analysis of AIM data was to assess the effect of amoxicillin versus placebo in reducing MC edema in patients with chronic LBP.

MATERIALS AND METHODS

The AIM study included 180 patients from six hospital outpatient clinics in Norway from 2015 to 2017.^{18,19} This report concerns MRI findings at one year for all patients with one-year MRI (n = 172) and reductions in MC edema in three subgroups (defined below) with MC edema at baseline (n = 141, n = 41, and n = 104). The inclusion

criteria for AIM were age 18 to 65 years, LBP for more than six months with an intensity of at least 5 (mean score on three 0-10 numerical rating scales), lumbar disk herniation on MRI in the preceding two years, and MC1 or MC2 (with height $\geq 10\%$ of the vertebral body height and diameter > 5 mm) at the previously herniated disk level. A prior disk herniation was required also in the Danish trial, based on a theory that the neovascularisation associated with disk herniation allows hematogenous bacterial contamination of the disk. All eligibility criteria are listed in Table A1 in the Supplemental File, Supplemental Digital Content 1, http:// links.lww.com/BRS/B937. Trial flowchart, trial methods, and baseline characteristics are published.¹⁸ The AIM trial, this present study, and the statistical analysis plans are registered at ClinicalTrials.gov (identifier: NCT02323412). All patients provided written informed consent prior to inclusion.

Summary of Trial Methods

Patients were randomised to receive oral amoxicillin 750 mg or placebo (maize starch) three times daily for 100 days. Amoxicillin in this dosage was used to re-assess the findings in the Danish trial, which used 500 or 1000 mg amoxicillin (plus clavulanic acid) three times daily for 100 days. The tablets had identical encapsulation, containers, and labeling. A third-party statistician created randomization lists using Stata 13 (StataCorp., TX, USA). Allocation was stratified by prior disk surgery (yes/no) and MC type [any MC1 (n=118) or MC2 only (n = 62)] at the previously herniated disk level(s), with a 1:1:1:1 allocation and random block sizes of four and six.¹⁹ The allocation sequence was concealed and centrally administered. All care providers, research staff, statisticians, and patients were blinded to the treatment allocation during data collection.

MRI Assessment

Baseline and one-year MRI of the lumbar spine were performed at six centres using identical protocols on the same type of 1.5-T scanner [Magnetom Avanto B19 or Avanto fit E11 (used for 16 one-year MRIs); Siemens Healthineers, Erlangen, Germany]. All MRIs included sagittal T1-weighted and T2-weighted fast spin-echo ("T1/ T2") and sagittal STIR images. The MRI parameters were identical between centres.²³ The integrated spine array coil was used, and no surface coils. Echo time (ms)/repetition time (ms) was 11/575 for T1, 87/3700 for T2, and 70/ 5530 for STIR. Echo train length was 5 for T1, 17 for T2 and 20 for STIR. Matrix was 384×269 for T1/T2 and 320×224 for STIR. Inversion time for STIR was $160 \ge$ ms. Slice thickness/spacing was 4/0.4 mm and field of view was 300×300 mm for all three sequences.

Three radiologists blinded to clinical outcomes and treatment allocation independently evaluated MRI findings.²³ All had > 10 years of experience in musculoskeletal MRI. The same three radiologists interpreted all baseline and one-year MRIs from all study centres. They scored changes in MRI findings by comparing one-year and baseline image slices from the same anatomical location side-by-side.

The Present Study

This study focused on MRI findings at the index level(s) only, that is, the level(s) with prior disk herniation and MC1 or MC2 at baseline, since this level was hypothesized to contain low-grade discitis that was the target for the treatment. All MRI variables were predefined and described in detail in the statistical analysis plan after the radiologists had performed a pilot study (n=8) to determine MRI evaluation criteria and align their evaluations. Pilot study patients were not included in the present study.

The following definitions were used:

- MCs on T1/T2: signal changes in the vertebral bone marrow that extend from the endplate but are not separated from the endplate, are not round-shaped and abutting the endplate with a smaller base than height (more likely focal fatty marrow or haemangiomas), and do not extend through the endplate (Schmorl's nodes).
- MC edema on STIR: a high STIR signal compared to normal vertebral body marrow, located in or abutting a region with MC on T1/T2 and/or shaped as an MC.²⁴
- MC edema on T1/T2: the type 1 part of any MC, defined by low signal on T1 and high signal on T2. Borderline type 1 versus type 2 MCs with high T2 signal but near isointense T1 signal were defined as type 2.

The following categorical variables were visually rated across all index level endplates at the one-year follow-up. STIR variables:

- 1ySTIRvol change: change in volume of high STIR signal (smaller, unchanged, larger).
- 1ySTIR change: change in STIR signal volume/ intensity combined (decreased, unchanged, increased).
- Largest 1ySTIR volume: score for largest volume of high STIR signal (0=0%, 1=<10%, 2=10%-<25%, 3=25%-50%, 4=>50% of vertebral body marrow volume).

T1/T2 variables:

- 1yMC1vol change: change in the volume of the type 1 part of MCs (smaller, unchanged, larger).
- 1yMCvol change: change in total MC volume (any MC type) (smaller, unchanged, larger).
- Largest 1yMC volume: score for largest volume of MC (scored 0-4 as for STIR volume).

At each index level endplate, a change on STIR or T1/T2 (*e.g.* "smaller") was noted if it was present on ≥ 2 slices and on ≥ 2 more slices than any opposite change (*e.g.* "larger"). In each patient, a variable was rated as "unchanged" if unchanged at all index level endplates, "smaller" if smaller at ≥ 1 endplate and larger at 0 endplates, and "larger" if

larger at ≥ 1 endplate and smaller at 0 endplates. If different endplates showed opposite changes, a change in the patient was reported if it outweighed any opposite change on ≥ 2 slices. Conclusive MRI findings were based on the three radiologists' majority or median rating. Figure 1 shows MRI examples of reduced MC edema.

Baseline data used here were previously reported:²⁰ largest STIR volume (largest volume of high STIR signal, scored 0–4 as above), largest MC volume (scored 1–4; 0 impossible at baseline), and STIR 1/2/3, a categorical composite variable based on edema abundance on STIR. STIR3 was noted if the high STIR signal (MC edema) fulfilled all the following criteria: volume $\geq 25\%$ and height > 50% of the vertebral body, maximum intensity increase $\geq 25\%$ (0%, normal vertebral body marrow; 100%, cerebrospinal fluid), and presence on both sides of the disk. STIR1 and STIR2 implied less severe high signals. At baseline, the inter-rater agreement (mean Fleiss' kappa across L4–S1) was 0.88, 0.81, and 0.86, for the presence of any MC/MC1/high STIR signal, 0.69 for MC volume score, and 0.56 for STIR volume score.^{23,25}

Predefined Exploratory Hypotheses

Our research hypothesis was that amoxicillin is superior to placebo in reducing MC edema from baseline to one-year follow-up on STIR (1ySTIR change) and T1/T2 (1yMC1vol change). The statistical null hypothesis was that amoxicillin does not differ from placebo in reducing MC edema. The statistical two-sided alternative hypothesis was that amoxicillin differs (any direction) from placebo in reducing MC edema.

Analyses

We report the frequency of one-year MRI findings in all 172 patients with a one-year MRI scan. The treatment effects of amoxicillin on MC edema were analyzed in subsamples of the per-protocol population (patients completing the trial without major protocol deviations). See the flowchart in Figure 2 and details in the Supplemental File, Supplemental Digital Content 1, http://links.lww.com/BRS/B937.

In a sample with MC edema on STIR at baseline (n = 141), logistic regression was performed with 1ySTIR change (dichotomised into decreased or not) as dependent variable. The independent variables were treatment group (amoxicillin or placebo=reference group) and prior disk surgery (yes/no). To assess the effect of amoxicillin within the STIR3 group (n=41), we added age, STIR3 (yes/no), and STIR3×treatment group (interaction term) as independent variables and compared marginal means (probabilities of "decreased" 1ySTIR change) between amoxicillin and placebo within the STIR3 group.

In the sample with MC edema on T1/T2 at baseline (n = 104), logistic regression was performed with 1yMC1-vol change (dichotomised into smaller or not) as dependent variable. The independent variables were treatment group (amoxicillin or placebo=reference group) and prior disk surgery (yes/no).

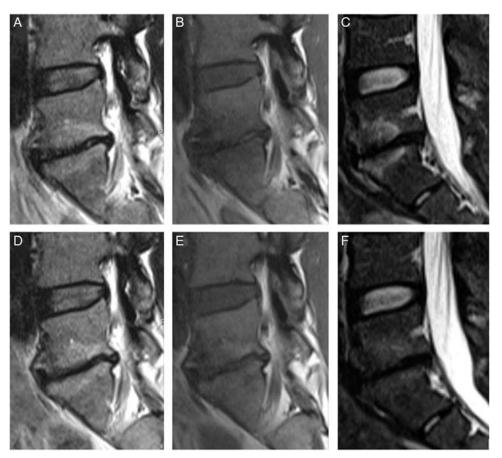

Figure 1. Examples of reduced Modic change (MC) edema. A–F, Example of MC edema at L5/S1. Baseline magnetic resonance imaging shows MC edema with high T2 signal (A), low T1 signal (B) [*i.e.* MC type 1 (MC1)], and high signal on short tau inversion recovery (STIR) (C). One-year magnetic resonance imaging shows unchanged T2 signal (D) and higher signal with some hyperintense areas on T1 (E) (*i.e.* smaller area of the type 1 part of the MC) and reduced area and intensity of high signal on STIR (*i.e.* decreased MC edema on STIR). T1/T2 indicates T1-weighted and T2-weighted fast spin-echo images.

The analyses were explorative, and the significance level was set at 0.05 (two-sided). Missing values were replaced with imputed values from a multiple-imputation model (Supplemental File, Table A2, Supplemental Digital Content 1, http://links.lww.com/BRS/B937). Interobserver agreement was analyzed using the Cohen kappa coefficient. All analyses were predefined in the statistical analysis plan (available at ClinicalTrials.gov). Analyses and imputations were performed using SPSS version 26 (IBM Corp., Armonk, NY).

RESULTS

Baseline characteristics of the AIM cohort (n = 180) are shown in Table A3 in the Supplemental File, Supplemental Digital Content 1, http://links.lww.com/BRS/B937. Oneyear MRI findings were generally similar in both treatment arms (n = 172) (Table 1).

Compared with placebo, amoxicillin did not reduce MC edema on STIR in patients with MC edema on STIR at baseline (n = 141) [odds ratio (OR): 1.0, 95% CI: 0.5, 2.0] or in the STIR3 group (n = 41). Based on marginal means, the probability of "decreased" 1ySTIR change (reduced edema) in the STIR3 group was 0.69 (95% CI: 0.47, 0.92) with amoxicillin and 0.61 (95% CI: 0.43, 0.80) with placebo

(OR: 1.4; P = 0.50 for interaction between STIR3 and treatment group). In both treatment groups, >50% of the patients had reduced edema at one year, both in the total STIR sample (Table 2) and in the STIR3 group (Table 3).

Compared to placebo, amoxicillin did not reduce the volume of the type 1 part of MCs on T1/T2 (1yMC1vol change) in the sample with MC1 at baseline (n = 104) (OR: 1.0, 95% CI: 0.5, 2.3). At one year, the type 1 part of MCs was smaller in > 50% of patients in both treatment groups (Table 4).

Mean Cohens' kappa for the MRI change variables ranged from 0.68 to 0.74, Table A4 in the Supplemental File, Supplemental Digital Content 1, http://links.lww.com/ BRS/B937.

Including also nonindex levels when assessing the effect of amoxicillin in reducing MC edema would not have changed the results in the analyzed samples. Edema reductions (yes or no) differed between all levels and the index level(s) in only 3 of the 141 patients on STIR and none of the 104 patients on T1/T2.

DISCUSSION

From baseline to one-year follow-up, amoxicillin did not reduce MC edema compared to placebo, neither on STIR

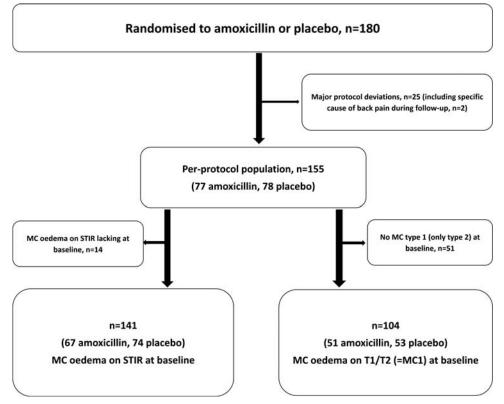

Figure 2. Definition of study samples. MC indicates Modic change; MC1, MC type 1; STIR, short tau inversion recovery; T1/T2, T1-weighted and T2-weighted fast spin-echo images.

nor on T1/T2 series. Edema declined in > 50% of patients regardless of treatment, which is in line with earlier observations that MC1 in many cases gradually transforms into MC2.^{24,26}

Our findings contrast with the Danish MC1 trial,¹⁷ which reported effect on MC volume at one-year followup (n = 144): "A significant decrease in volume was observed in the antibiotic group, where changes of volume 2–4 were reduced to volume 1 (P = 0.05). This reduction was not observed in the placebo group." The number of patients with volume reduction was not given. At one year, 10 patients in both treatment arms had no MCs.¹⁷ It is not clear why the results differed between the two trials. Most patients (>80%) had MC volume 2 to 4 at baseline in both studies, using the same volume scoring system. It was not reported in the Danish trial whether one-year and baseline images were evaluated separately or compared to ascertain reliable assessment of changes in MRI findings.²⁷

It is possible that one-year of follow-up is too short to detect an effect of antibiotic treatment on MC edema caused by a low-grade disk infection. There is a lack of trials evaluating the effects of antibiotics on bone edema in patients with verified low-grade bacterial disk infections. Bone edema due to infectious spondylodiscitis may persist and even increase during the first 1 to 4 months after treatment initiation.^{28–32} The edema may persist for years, but usually subsides within 4 to 9 months.^{33–35} In a study by Zarrouk *et al*,³⁵ edema persisted in 75% of patients at

3 months and 15% at 6 months. Euba *et al*³³ found bone edema in 70% of patients at a median of six months after the end of treatment. These studies^{28–34} involved patients referred by clinicians for follow-up MRI. Those not referred (68%–84% in two samples)^{30,33} may have been less likely to have persistent edema. If the MC edema in our cohort was due to a vertebral disk infection, and amoxicillin treatment was effective, we would expect to find less edema in the amoxicillin-treated group than in the placebo group at one-year follow-up.

Strengths and Limitations

The strengths of this study include the use of identical MRI protocols in all centres at baseline and at one-year follow-up. Three experienced musculoskeletal radiologists evaluated changes in MC edema, and their inter-rater agreement was good. Treatment allocation was stratified by MC type, strengthening the results in the MC1 group (n = 104). There was little missing data. Only 4% (8/180) lacked a one-year MRI scan.

An important limitation is the use of per-protocol analyses to assess treatment effects. This increases the risk of bias compared with the use of the intention-to-treat population. However, we found it relevant to focus on the actual effect of amoxicillin, not the effect of randomization to amoxicillin. The STIR samples were defined after all the participants were enrolled, which also implies a risk of bias. In the small STIR3 subsample (n=41), the estimates had wide 95% CIs, reflecting low statistical power. Our results

	Amoxicillin Group* (N = 83)	Placebo Group* (N = 89)
Variable	n (%)	n (%)
1ySTIR change—change in MC-related STIR signal (intens	sity and volume combined) from baseline	e to one year
Decreased	37 (45)	42 (47)
Unchanged, STIR signal at one year and baseline	19 (23)	25 (28)
Unchanged, no STIR signal at one year or baseline	10 (12)	4 (4)
Increased	17 (20)	18 (20)
1ySTIRvol change—change in volume of MC-related STIF	R signal from baseline to one year	
Smaller	32 (39)	39 (44)
Unchanged, STIR signal at one year and baseline	23 (28)	28 (31)
Unchanged, no STIR signal at one year or baseline	10 (12)	4 (4)
Larger	18 (22)	18 (20)
Largest 1ySTIR volume—highest score at an index level e	ndplate (% of vertebral body marrow vo	lume)
0%	10 (12)	10 (11)
1 (<10%)	29 (35)	41 (46)
2 (<25%)	31 (37)	17 (19)
3 (25%–50%)	11 (13)	17 (19)
4 (>50%)	2 (2)	4 (4)
Change in score for largest STIR volume from baseline to	one year	
Lower	24 (29)	27 (30)
Unchanged, STIR signal at one year and baseline	43 (52)	50 (56)
Unchanged, no STIR signal at one year or baseline	10 (12)	4 (4)
Higher	6 (7)	8 (9)
1yMC1vol change—change in the volume of the type 1 g	part of MCs from baseline to one year	
Smaller	30 (36)	34 (38)
Unchanged, MC type 1 at one year and baseline	13 (16)	15 (17)
Unchanged, no MC type 1 at one year or baseline	24 (29)	25 (28)
Larger	16 (19)	15 (17)
1yMCvol change—change in total MC volume (any MC t	type) from baseline to one year	
Smaller	1 (1)	0
Unchanged	62 (75)	65 (73)
Larger	20 (24)	24 (27)
Largest 1yMC volume—highest score at an index level er	ndplate (% of vertebral body marrow vol	ume)
0%	0	0
1 (<10%)	13 (16)	15 (17)
2 (<25%)	34 (41)	31 (35)
3 (25%-50%)	28 (34)	29 (33)
4 (> 50%)	8 (10)	14 (16)

MC indicates Modic change; MRI, magnetic resonance imaging; STIR, short tau inversion recovery.

were restricted to patients with prior lumbar disk herniation. We used previously unvalidated categorical MRI edema change variables that were visually rated. We did not use measurements because measuring volume and intensity by hand-drawing regions of interest on all relevant image slices would have been very time-consuming. Automated computer-based techniques are being developed but were not available to us. We may have missed differences in edema reduction by classifying edema as reduced or not, and not by degree of reduction. However, it seems unlikely to observe no difference in the frequency of edema reduction if the degree of reduction clearly differs. If amoxicillin influences MC edema, it is also unlikely to observe similar frequencies of increased MC edema between the treatment groups (Tables 2–4).

Sample With Edema on STIR in Baseline				
	Amoxicillin Group, N = 65*	Placebo Group, N = 74		
1ySTIR Change	n (%)	n (%)		
Decreased	34 (52.3)	39 (52.7)		
Unchanged	18 (27.7)	19 (25.7)		
Increased	13 (20.0)	16 (21.6)		

*One-year MRI is lacking for 2 of 67 patients.

1ySTIR change indicates change in MC edema on STIR from baseline to one year based on volume/intensity of high signal; MC, Modic change; STIR, short tau inversion recovery.

Finally, since amoxicillin did not reduce MC edema, we did not assess whether reduced MC edema mediated any effect of amoxicillin on clinical outcomes. The relationship between reduced MC edema and clinical outcomes, regardless of treatment group, will be reported in a separate paper.

Interpretation and Implications

The present results support the previous clinical results of the AIM study, which did not show clinically important effects of amoxicillin compared to placebo.^{19,36} Interestingly, our results do not suggest a biological effect of amoxicillin on MC edema in the small subgroup with the most abundant edema at baseline.²⁰ We cannot exclude the possibility that MC edema may require a longer time to decline in response to amoxicillin treatment in lowgrade infectious discitis. However, based on relevant prior research, it is unlikely to see no effect of amoxicillin on MC edema at one-year follow-up, if the edema is due to a disk infection and amoxicillin is an effective treatment for the infection. Previous studies have not reported any antiinflammatory effect of amoxicillin.^{37,38} The current and previous results from the AIM study do not support the use of antibiotic treatment for chronic LBP with MCs.

TABLE 3. Change in MC Edema on STIR inSTIR3 Sample With AbundantBaseline Edema				
	Amoxicillin Group, N = 20	Placebo Group, N = 21		
1ySTIR change	n (%)	n (%)		
Decreased	14 (70.0)	12 (57.1)		
Unchanged	4 (20.0)	6 (28.6)		
Increased	2 (10.0)	3 (14 3)		

1ySTIR change indicates change in MC edema on STIR from baseline to one year based on volume/intensity of high signal; MC, Modic change; STIR, short tau inversion recovery.

Sample With Edema (MC1) at Baseline				
1yMC1vol Change	Amoxicillin Group, N = 49*	Placebo Group, N = 53		
	n (%)	n (%)		
Smaller	28 (57.1)	31 (58.5)		
Unchanged	13 (26.5)	14 (26.4)		
Larger	8 (16.3)	8 (15.1)		

TABLE 4 Change in MC Edema on T1/T2 i

1yMC1vol change indicates change in volume of the type 1 part of MCs on T1/T2-weighted fast spin-echo images from baseline to one year; MC, Modic change; MC1, MC type 1.

CONCLUSION

In patients with MCs and chronic LBP, amoxicillin did not reduce MC edema compared with placebo.

> Key Points

- Previously, the AIM study showed a small, clinically insignificant effect of amoxicillin on pain-related disability in patients with chronic LBP and MC type 1 (edema type).
- □ In the present analyses of AIM data, amoxicillin did not reduce MC edema on STIR or T1/T2 series compared to placebo from baseline to one-year follow-up.
- □ MC edema declined in > 50% of patients in both treatment groups.

Acknowledgments

The authors thank their collaborators in the AIM study group for their contributions.

References

- 1. Modic MT, Masaryk TJ, Ross JS, et al. Imaging of degenerative disk disease. *Radiology*. 1988;168:177-86.
- Modic MT, Steinberg PM, Ross JS, et al. Degenerative disk disease: assessment of changes in vertebral body marrow with MR imaging. *Radiology*. 1988;166:193–9.
- 3. Herlin C, Kjaer P, Espeland A, et al. Modic changes-their associations with low back pain and activity limitation: a systematic literature review and meta-analysis. *PloS One*. 2018;13:e0200677.
- 4. Jensen TS, Karppinen J, Sorensen JS, et al. Vertebral endplate signal changes (Modic change): a systematic literature review of prevalence and association with non-specific low back pain. *Eur Spine J.* 2008;17:1407–22.
- 5. Mok FP, Samartzis D, Karppinen J, et al. Modic changes of the lumbar spine: prevalence, risk factors, and association with disc degeneration and low back pain in a large-scale population-based cohort. *Spine J.* 2016;16:32–41.
- Sahin B, Akkaya E. Modic changes and its association with other MRI phenotypes in east Anatolian low back pain patients. Br J Neurosurg. 2022;36:487–93.

- 7. Teraguchi M, Hashizume H, Oka H, et al. Detailed subphenotyping of lumbar Modic changes and their association with low back pain in a large population-based study: the Wakayama spine study. *Pain Ther*. 2021;11:57–71.
- 8. Dudli S, Fields AJ, Samartzis D, et al. Pathobiology of Modic changes. *Eur Spine J.* 2016;25:3723-4.
- Albert HB, Lambert P, Rollason J, et al. Does nuclear tissue infected with bacteria following disc herniations lead to Modic changes in the adjacent vertebrae? *Eur Spine J.* 2013;22:690–6.
 Capoor MN, Birkenmaier C, Wang JC, et al. A review of
- Capoor MN, Birkenmaier C, Wang JC, et al. A review of microscopy-based evidence for the association of *Propionibacterium acnes* biofilms in degenerative disc disease and other diseased human tissue. *Eur Spine J.* 2019;28:2951–71.
- 11. Dudli S, Liebenberg E, Magnitsky S, et al. *Propionibacterium acnes* infected intervertebral discs cause vertebral bone marrow lesions consistent with Modic changes. J Orthop Res. 2016;34:1447–55.
- Rollason J, McDowell A, Albert HB, et al. Genotypic and antimicrobial characterisation of *Propionibacterium acnes* isolates from surgically excised lumbar disc herniations. *Biomed Res Int.* 2013;2013:530382.
- 13. Stirling A, Worthington T, Rafiq M, et al. Association between sciatica and *Propionibacterium acnes*. *Lancet*. 2001;357:2024–5.
- 14. Ben-Galim P, Rand N, Giladi M, et al. Association between sciatica and microbial infection: true infection or culture contamination? *Spine*. 2006;31:2507–9.
- 15. McLorinan GC, Glenn JV, McMullan MG, et al. *Propionibacterium acnes* wound contamination at the time of spinal surgery. *Clin Orthop Relat Res.* 2005;437:67–73.
- Rigal J, Thelen T, Byrne F, et al. Prospective study using anterior approach did not show association between Modic 1 changes and low grade infection in lumbar spine. *Eur Spine J.* 2016;25:1000–5.
- Albert HB, Sorensen JS, Christensen BS, et al. Antibiotic treatment in patients with chronic low back pain and vertebral bone edema (Modic type 1 changes): a double-blind randomized clinical controlled trial of efficacy. *Eur Spine J.* 2013;22:697–707.
- 18. Storheim K, Espeland A, Grovle L, et al. Antibiotic treatment In patients with chronic low back pain and Modic changes (the AIM study): study protocol for a randomised controlled trial. *Trials*. 2017;18:596.
- 19. Braten LCH, Rolfsen MP, Espeland A, et al. Efficacy of antibiotic treatment in patients with chronic low back pain and Modic changes (the AIM study): double blind, randomised, placebo controlled, multicentre trial. *BMJ*. 2019;367:15654.
- Kristoffersen PM, Braten LCH, Vetti N, et al. Oedema on STIR modified the effect of amoxicillin as treatment for chronic low back pain with Modic changes-subgroup analysis of a randomized trial. *Eur Radiol.* 2021;6:4285–97.
- 21. Feng Z, Liu Y, Wei W, et al. Type II Modic changes may not always represent fat degeneration: a study using MR fat suppression sequence. *Spine*. 2016;41:E987–94.
- 22. Finkenstaedt T, Del Grande F, Bolog N, et al. Modic type 1 changes: detection performance of fat-suppressed fluid-sensitive MRI sequences. *Fortschr Geb Rontgenstr Nuklearmed*. 2017;190:152–60.

- 23. Kristoffersen PM, Vetti N, Storheim K, et al. Short tau inversion recovery MRI of Modic changes: a reliability study. *Acta Radiol Open.* 2020;9:2058460120902402.
- Hutton MJ, Bayer JH, Powell JM. Modic vertebral body changes: the natural history as assessed by consecutive magnetic resonance imaging. *Spine*. 2011;36:2304–7.
- 25. Fleiss JL, Levin B, Paik MC. Statistical Methods for Rates and Proportionsed. 3rd ed. New York: Wiley; 2013.
- Mitra D, Cassar-Pullicino VN, McCall IW. Longitudinal study of vertebral type-1 end-plate changes on MR of the lumbar spine. *Eur Radiol.* 2004;14:1574–81.
- Berg L, Gjertsen O, Hellum C, et al. Reliability of change in lumbar MRI findings over time in patients with and without disc prosthesis—comparing two different image evaluation methods. *Skeletal Radiol.* 2012;41:1547–57.
- 28. Ahn KS, Kang CH, Hong SJ, et al. The correlation between follow-up MRI findings and laboratory results in pyogenic spondylodiscitis. *BMC Musculoskelet Disord*. 2020;21:428.
- Baxi S, Malani PN, Gomez-Hassan D, et al. Association Between follow-up magnetic resonance imaging and clinical status among patients with spinal infections. *Infect Dis Clin Pract (Baltim Md)*. 2012;20:326–9.
- 30. Carragee EJ. The clinical use of magnetic resonance imaging in pyogenic vertebral osteomyelitis. *Spine*. 1997;22:780–5.
- Kowalski TJ, Berbari EF, Huddleston PM, et al. Do follow-up imaging examinations provide useful prognostic information in patients with spine infection? *Clin Infect Dis.* 2006;43:172–9.
- Kowalski TJ, Layton KF, Berbari EF, et al. Follow-up MR imaging in patients with pyogenic spine infections: lack of correlation with clinical features. *Am J Neuroradiol*. 2007;28:693–9.
- 33. Euba G, Narvaez JA, Nolla JM, et al. Long-term clinical and radiological magnetic resonance imaging outcome of abscessassociated spontaneous pyogenic vertebral osteomyelitis under conservative management. *Semin Arthritis Rheum*. 2008;38: 28–40.
- Wang Q, Babyn P, Branson H, et al. Utility of MRI in the followup of pyogenic spinal infection in children. *Pediatr Radiol.* 2010;40:118–30.
- Zarrouk V, Feydy A, Salles F, et al. Imaging does not predict the clinical outcome of bacterial vertebral osteomyelitis. *Rheumatol*ogy (Oxford). 2007;46:292–5.
- 36. Braten LCH, Grovle L, Espeland A, et al. Clinical effect modifiers of antibiotic treatment in patients with chronic low back pain and Modic changes—secondary analyses of a randomised, placebocontrolled trial (the AIM study). BMC Musculoskelet Disord. 2020;21:458.
- 37. Demartini G, Esposti D, Marthyn P, et al. Effect of multiple doses of clarithromycin and amoxicillin on IL-6, IFNgamma and IL-10 plasma levels in patients with community acquired pneumonia. *J Chemother*. 2004;16:82–5.
- 38. Melhus A, Ryan AF. Effects of amoxicillin on cytokine and osteocalcin expression in bone tissue during experimental acute otitis media. *Cytokine*. 2004;25:254–9.